

# Lecture 3: Medical Imaging

CSCI6410/EPAH6410/CSCI4148

Finlay Maguire (finlay.maguire@dal.ca)

# Learning Overview

- Many types of medical imaging data and their respective formats
- DICOM file format is ubiquitous but complex
- Medical imaging data analysis involves many different questions
- Lots of different machine learning paradigms are used to handle challenges of medical image data
- Traditional computer vision approaches
- Deep learning enables learning features/representations
- Convolutions key to capturing spatial relationships
- Augmentation and generative models enable better training with limited data
- Transfer learning and joint-embedding transformer models hugely expand training options
- Machine learning in medical image analysis is very promising but has several major hurdles to broad acceptance

What kind of image data is there in medicine?

# Imaging intensive specialties: Radiology & Pathology

- **Radiologists:** collection and interpretation of medical imaging data (including using imaging to guide minimally-invasive procedures). Often specialise in body parts or types of imaging.
- **Nuclear Medicine:** imaging/intervention involving radioisotopes
- Medical Physicists, Technologists, Sonographers, Technician
- **Pathologists:** study of tissue/samples taken from human body, extensive use of microscopy and staining. Often specialise in body parts and/or analysis methods (e.g., molecular pathology)
- **Other specialties:** many other specialties use imaging/image data (e.g., emergency medicine)



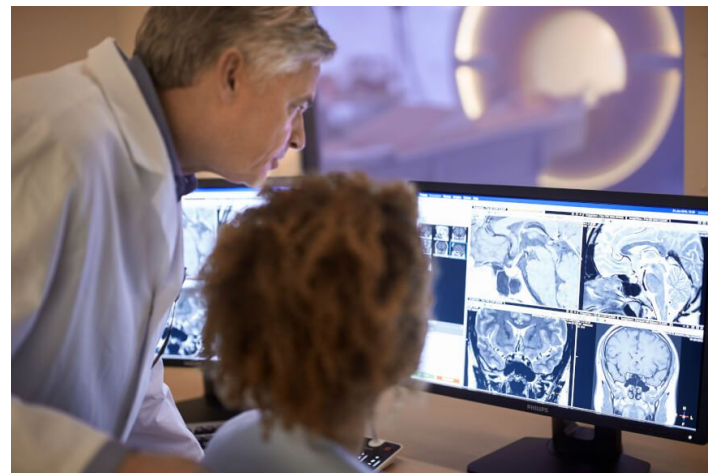

[https://commons.wikimedia.org/wiki/File:Radiologist\\_interpreting\\_MRI.jpg](https://commons.wikimedia.org/wiki/File:Radiologist_interpreting_MRI.jpg)



# Patient can have many imaging modalities

45 year old male presents to Emergency with abdominal pain:

1. Emergency performs **ultrasound** finding a kidney lesion
2. Radiology performs **CT** on lesion suggestive of renal cancer needing resectioning by Urology
3. Given tumour size Radiology performs pre-operative **MRI** to guide surgery
4. Oncology request **PET-CT** to check for metastasis but no evidence
5. Urology resect tumour and send to Pathology who perform **histopathological slide imaging** to confirm renal cell carcinoma
6. Due to high-patient risk, regular follow up **PET-CT** performed by Radiology
7. Patient returns to Emergency with leg weakness 1-2 years later
8. Radiology performs **MRI** and identifies a malignant spinal cord compression.
9. Radiation oncology perform **CT-guided** emergency radiotherapy

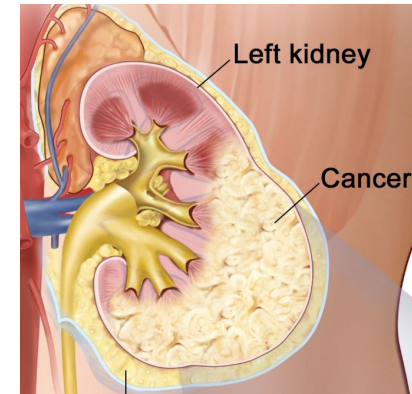

# 1-dimensional “image data”

- Many diagnostic tests involve imaging (***culture density, ELISA, antibiotic susceptibility testing, Illumina DNA sequencing***)
- Images can be an intermediate format
- Intermediate formats don't always need stored/further analysed.
- Image analysis trivial and/or hard-coded into machine



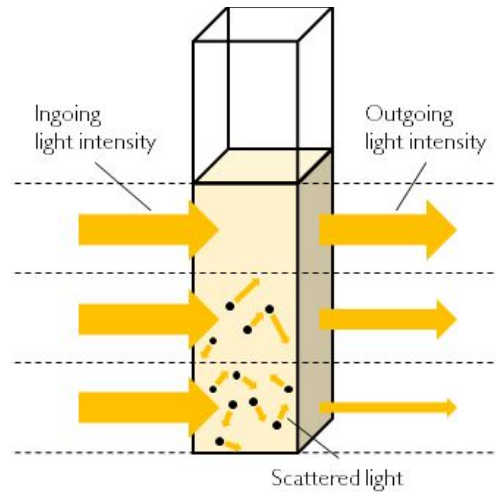

aquila biolabs 2020



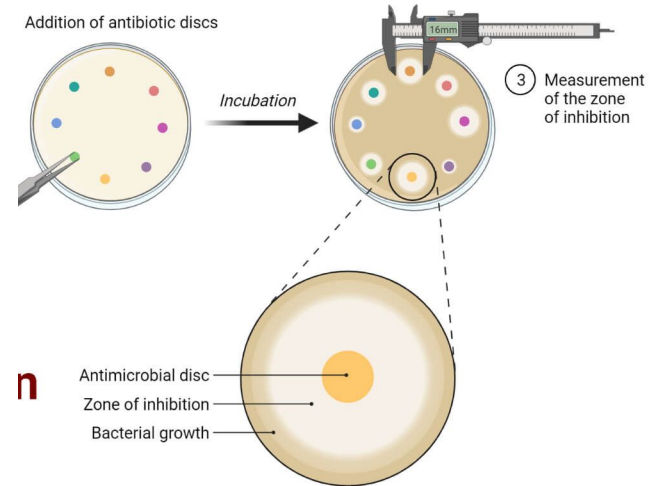

<https://microbenotes.com/kirby-bauer-disc-diffusion/>



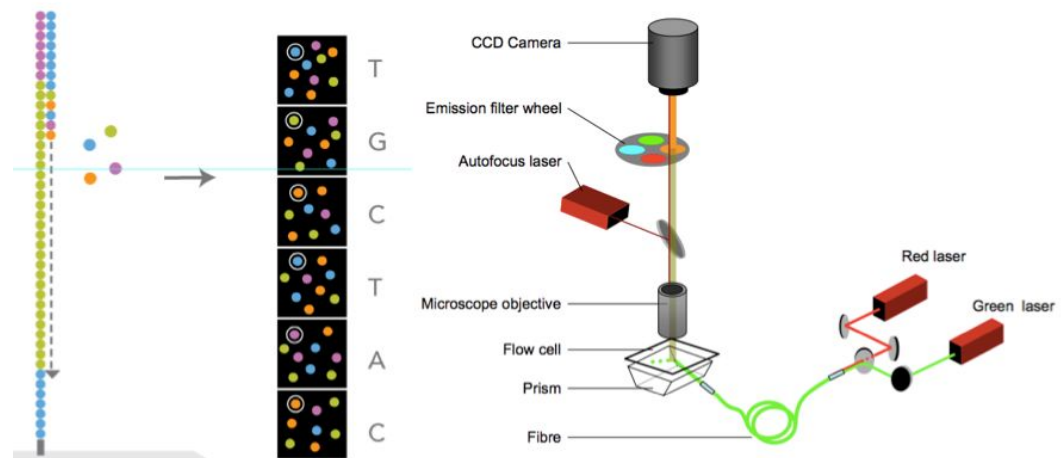

<http://enseqlopedia.com/2014/01/nextseq-500s-new-chemistry-described/>

# 2-dimensional grayscale images: X-ray

- Use of **x-rays** to image bone and soft tissue anatomy (special case: mammograms)
- **Pro:** low radiation dose, cheap, common, quick, standardised units
- **Con:** limited tissue density range & metal artefacts
- **Data type:** grayscale image (2D matrix of whiteness intensities), many formats but Digital Imaging and Communications in Medicine (DICOM) standard (size is device/scale dependent)



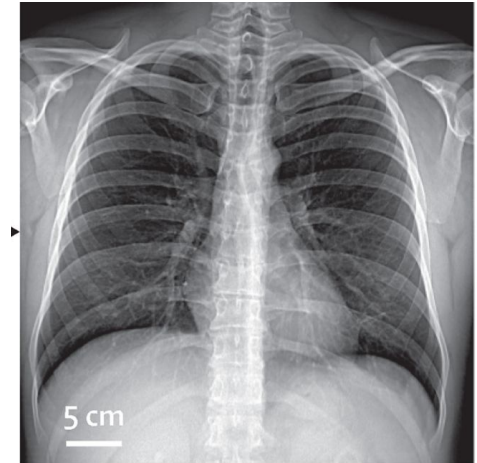

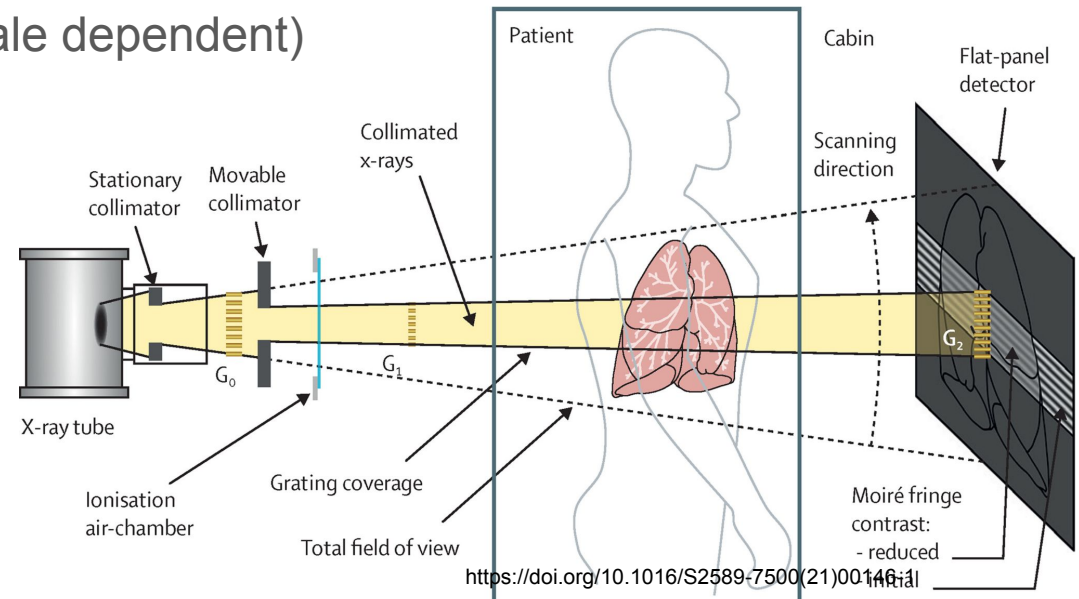

# 2-dimensional colour images: Whole Slide Imaging

- Digital **scanning/photography** of microscopy slides (including staining/fluorescence)
- **Pro**: sharing/embedded reports, automated analyses, reproducibility
- **Con**: large images (>10GB), sensitive to scanner/preparation
- **Data type**: 3-channel colour image (3D tensor with R,G,B intensities)

TIF/JPEG2000/DICOM



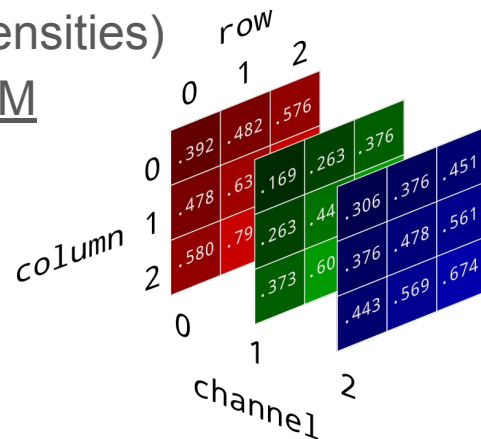

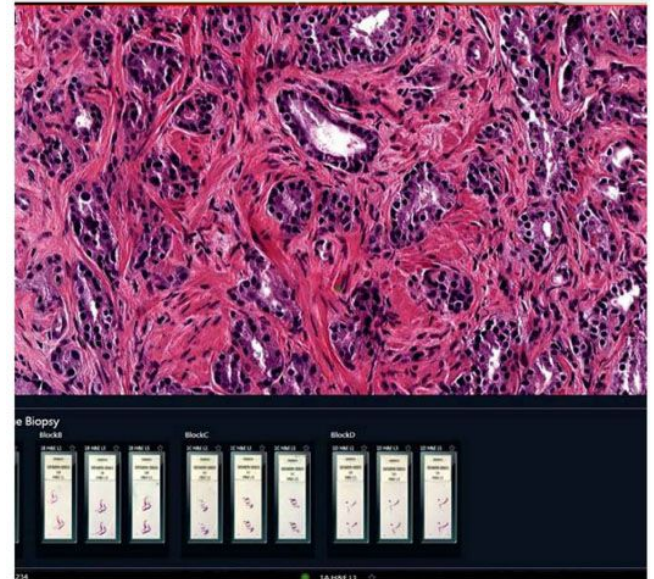

# 2-dimensional colour images: Fundus Photography

- Imaging of the **retina** (back of eye); can directly see blood vessel and optic nerves. Shows symptoms of glaucoma, macular degeneration, and diabetic retinopathy.
- **Colour Fundus Photography**: 2D colour photo of retina. **Multi-field** to capture central and peripheral retina
- **Pro**: Cheap and fast!
- **Con**: less fine-grained detail  
Than OCT/angiography  
Quality varies with opacity  
(e.g., cataracts)
- **Datatype**: 3-channel colour image



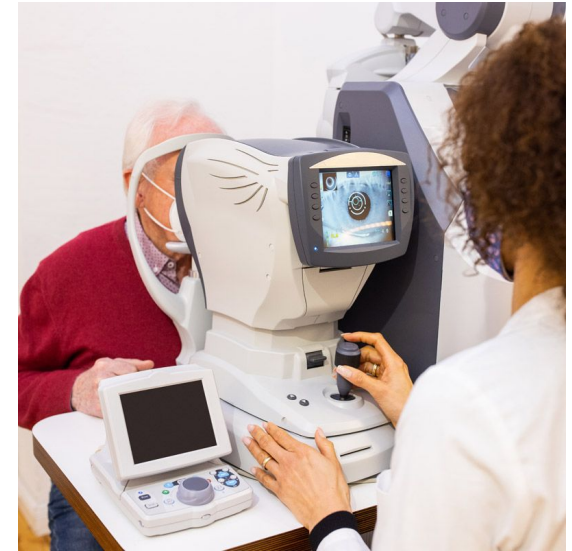

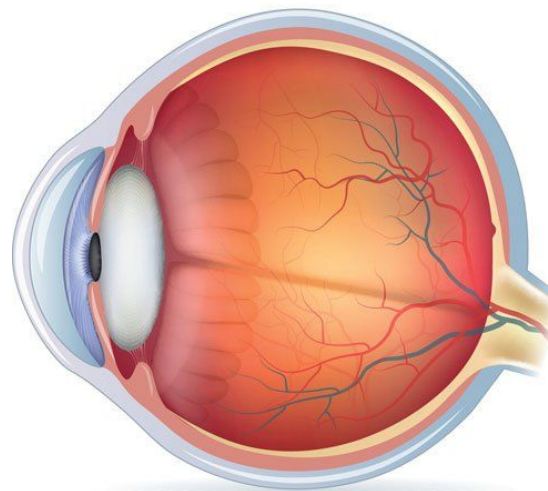

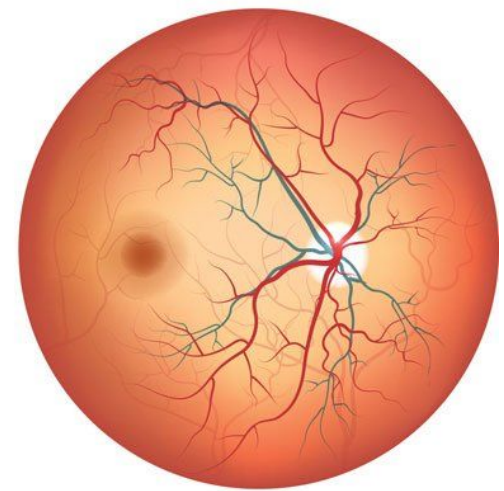

# Tomographic/2D slices: Computed Tomography (CT)

- **X-rays** in 1000-5000 slices/helical pattern computationally processed into pseudo-3D for any organ system
- **Pro:** great capture of anatomical detail, fast, broader than X-ray (contrast capture of organ/vessels), standardised units
- **Con:** higher radiation dose, relatively expensive & metal artefacts
- **Data Type:** reconstructed grayscale image (3D matrix of whiteness intensities); multiple individual 2D grayscale slides; DICOM



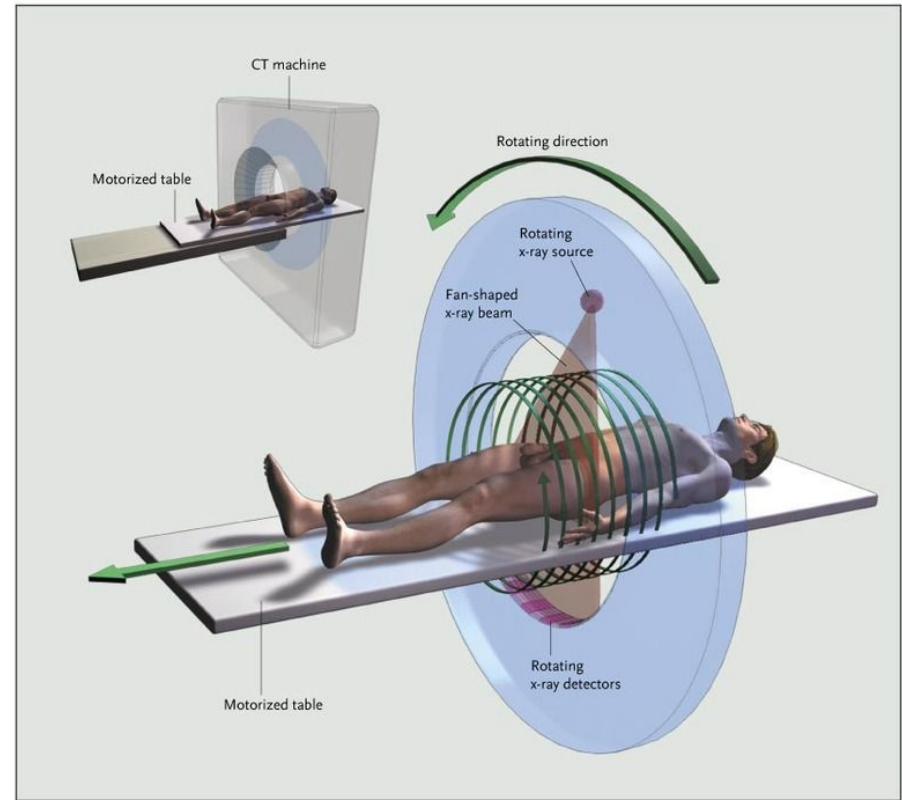

10.1056/NEJMra072149

*Pseudo-coloured  
Dual Energy  
Contrast CT*

Clínica Universidad de Navarra,  
Pamplona, Spain / Siemens  
Healthineers



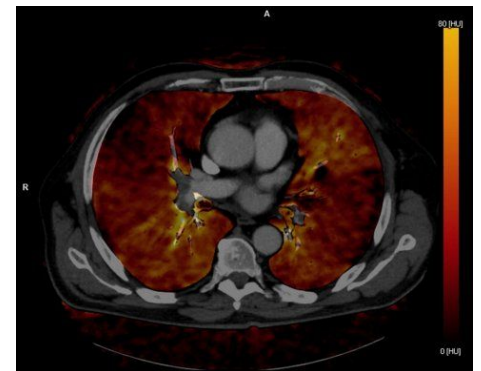

# 2D video: Fluoroscopy



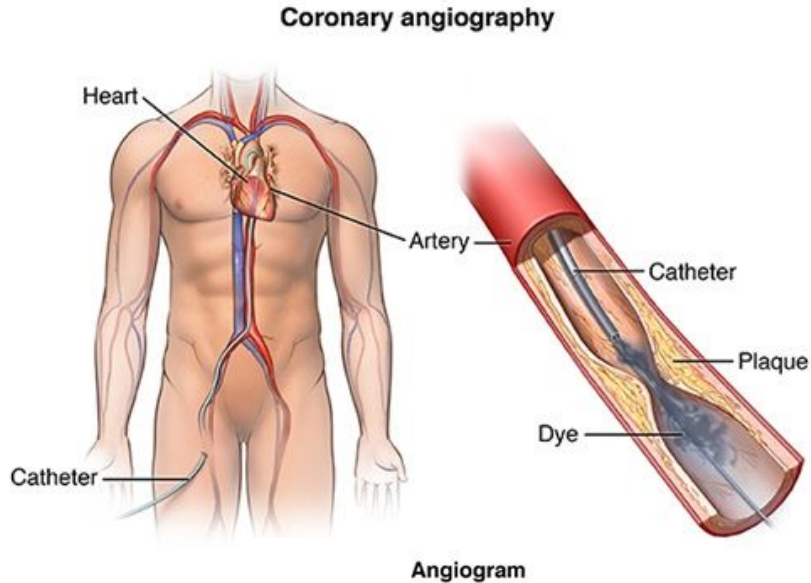

**Angiogram**



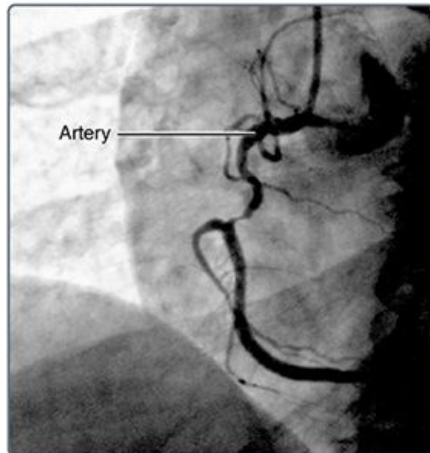

<https://www.hopkinsmedicine.org/health/treatment-tests-and-therapies/cardiac-catheterization>

- **X-ray** collected in a **time-series** with contrast medium used to guide procedures or evaluate change over time (angiography)
- **Pro:** real-time imaging, widely available, relatively cheap
- **Con:** more expensive and higher radiation dose than X-ray alone
- **Data:** Series of 2D grayscale (3D tensor): DICOM

# 3D imaging: Magnetic Resonance Imaging (MRI)

- 3D images constructed from **radiofrequency pulse** perturbation of body atoms (with a magnetic moment protons>neutrons) aligned by strong **magnetic field** (with or without contrast). Can be optimised for blood flow (fMRI)
- **Pro:** detailed multiplanar/3D imaging without contrast, better depiction of soft-tissue than CT, no radiation, painless
- **Con:** Expensive, tissue-specific noise, non-standardised units, lots of required space, susceptible to patient movement => can require sedation.
- **Data:** 3D grayscale tensor; 2D grayscale slices; 4D timeseries;

DICOM

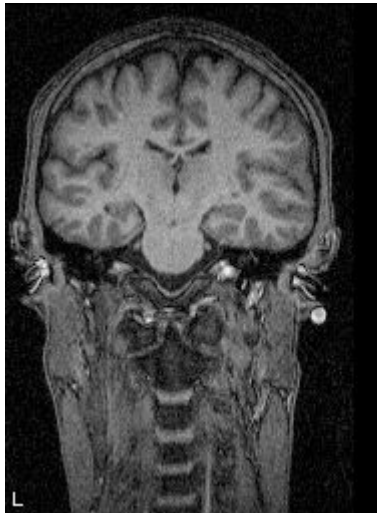

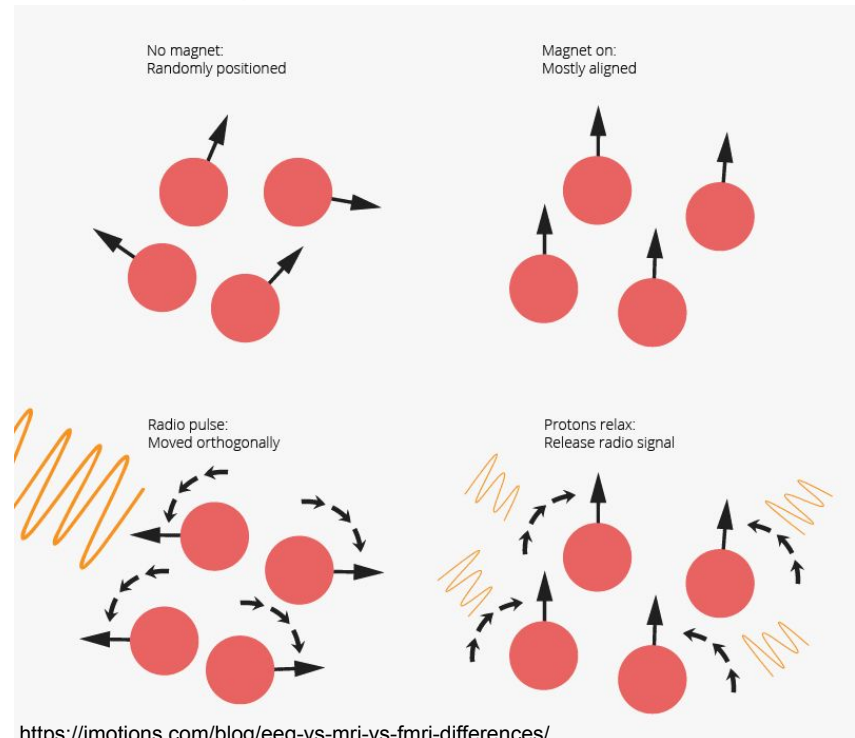

# 4D imaging: Positron Emission Tomography (PET)

- Time-series of detected **positrons** from radiolabelled fludeoxyglucose or O-15 to detect tissue/lesions with high metabolic activity
- **Pro:** measures function, painless
- **Con:** poor anatomy resolution (combine with CT/MRI), very expensive, radioactive tracer
- **Data:** 4D tensor DICOM (5D colour PET-CT/MRI or 3D fixed time-point).
- SPECT and fMRI also offer dynamic functional imaging options

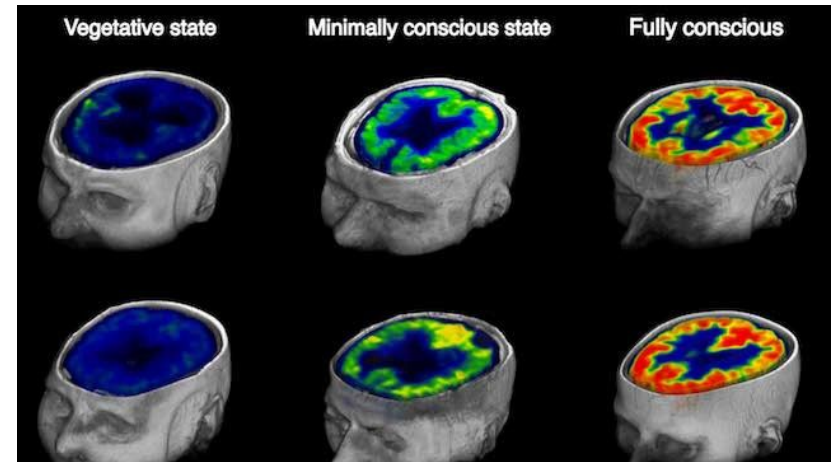

<https://sciencebasedmedicine.org/pet-scans-predict-coma-outcome/>

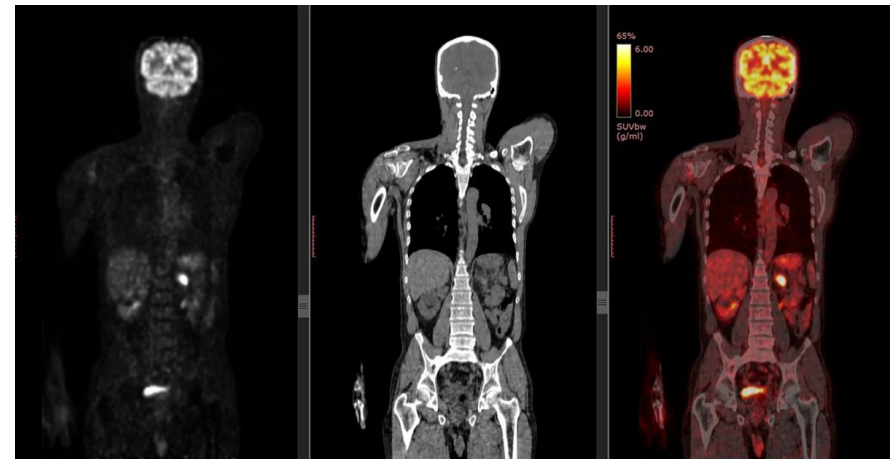

# Many formats: Ultrasound

- Uses **sound waves** and echo pattern to image internal structures (soft tissue/organ/vessels)
- **Pro:** real-time imaging, no radiation, portable
- **Con:** operator skill dependent, huge image variation depending on operator, patient anatomy, more expensive than X-ray
- **Many types:** *elastography, doppler, triplex, transvaginal, endoscopic*
- **Data type:** be rendered as 2D, 2D-slices, 3D or 4D! DICOM



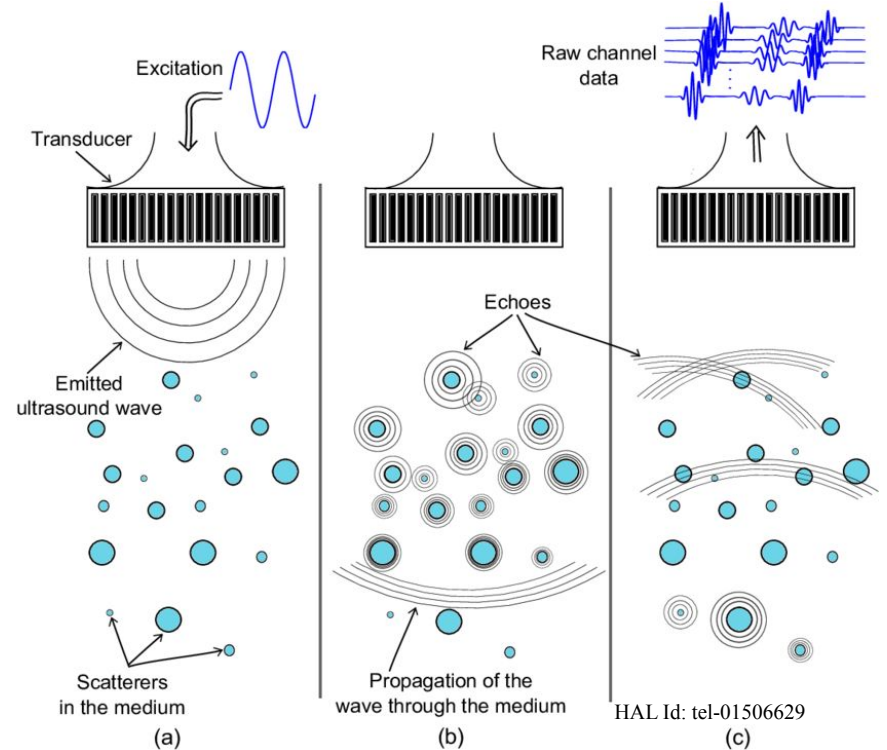

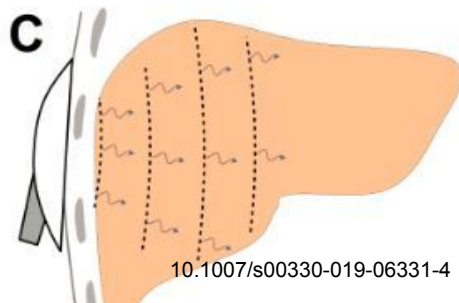

10.1007/s00330-019-06331-4

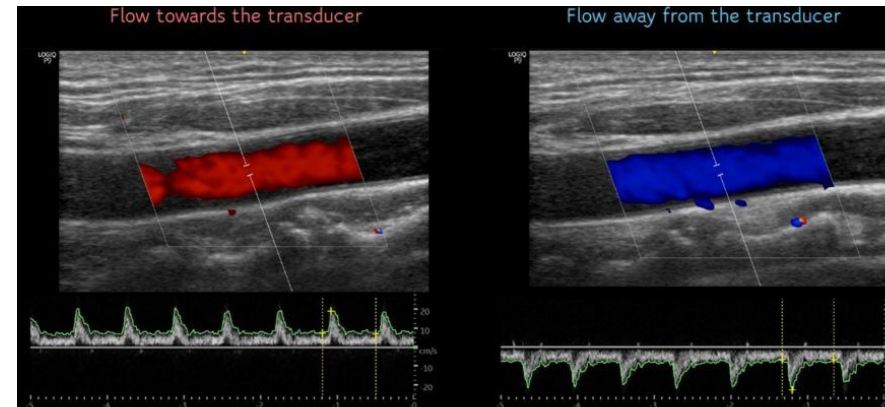

# Overview of medical image data

- Point measure (1D - single value): optical density/turbidity/fluorescence
- Project/Planar imaging (2D matrix of pixels): X-ray
- Tomographic/Multislice Imaging (3D tensor of pixels): a series of images representing slices through a volume: CT, Optical Coherence Tomography  
Angiography
- 3-dimensional/Volume (3D tensor of voxels): MRI
- Dynamic Series (4D tensor of voxels): fMRI/PET-CT/MRI
  
- 45 year old male presents to Emergency with abdominal pain: 100-1000s of GB of imaging data in a variety of different imaging formats/modalities (mostly as DICOM files)

# DICOM Data Format

- Standardised file format split into preamble and image information
- Preamble contains key metadata:
  - **Pixel depth:** number of bits encoding each pixel/voxel (e.g., 8/32/64-bits)
  - **Samples per Pixel/Number of Channels:** number of values encoding each pixel/voxel e.g., monochrome = 1 channel, colour = 3 channels (R,G,B)
  - **Spatial resolution:** size of smallest discernible feature
  - **Other Embedded Metadata:** capture frequency/contrast/capture model/patient size (important for normalising across your data)
- Image data: image matrix/tensors (nominally integer only although scaling is possible)
- Many other proprietary formats exist but DICOM is mostly successful as a standard



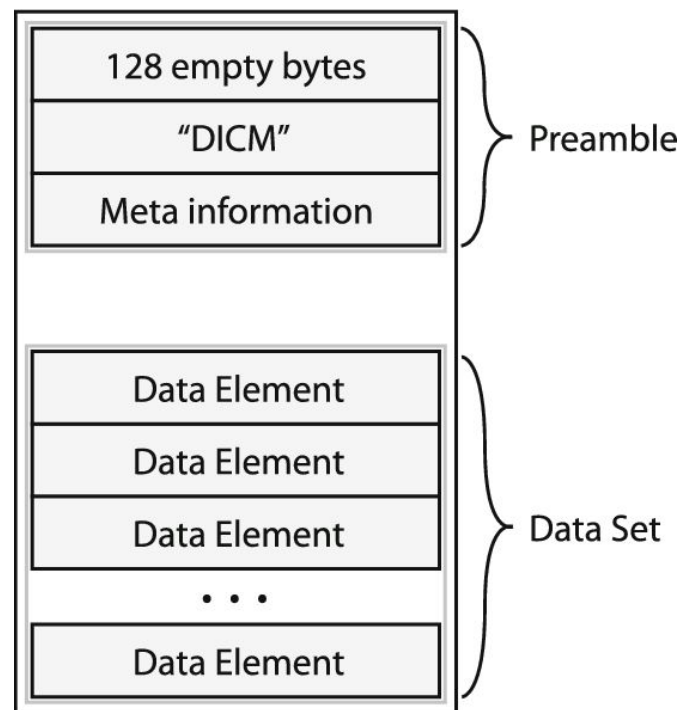

What kind of analysis task would we want to do using these images?

# Lots of things we may want to do using medical images



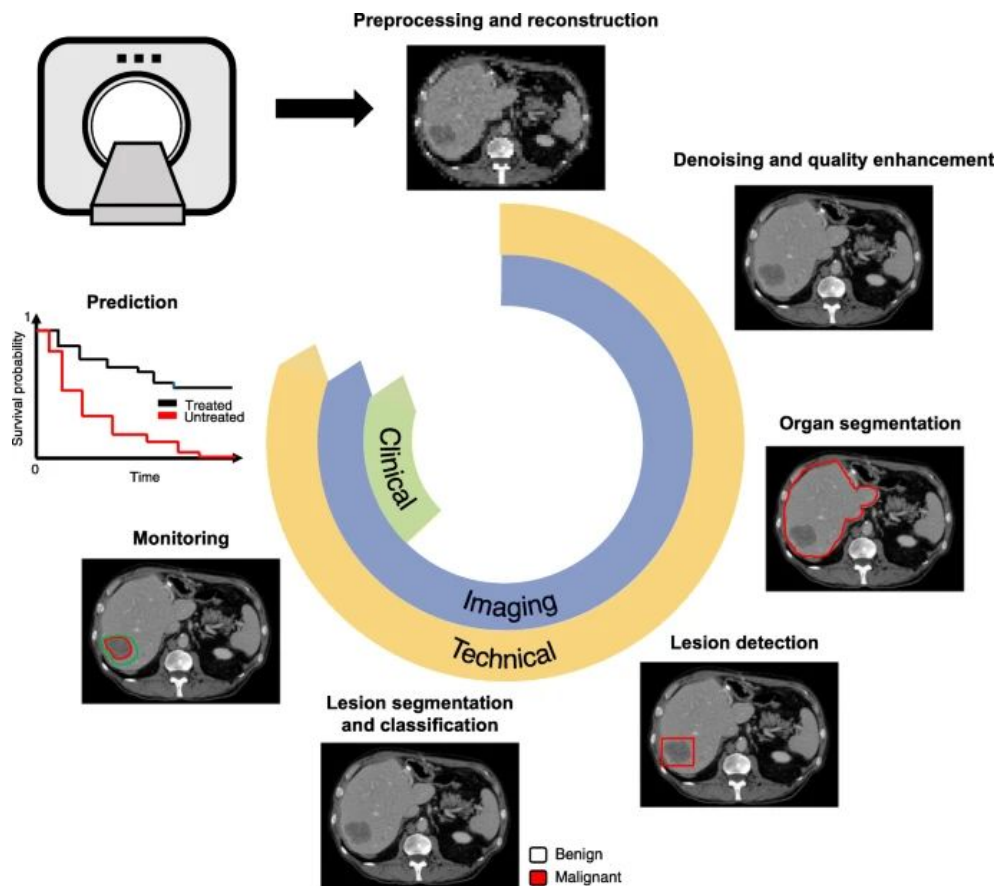

- **Image preprocessing:** super resolution, densification
- **Registration:** align spatial coordinates of images into 1 common system (PET + MRI)
- **Detection:** highlighting specific elements (anomaly/lesion/artefacts)
- **Segmentation:** delineation or volume extraction of target object (organ/lesion)
- **Classification:** distinguish classes of objects (benign vs malignant lesion)
- **Monitoring:** longitudinal measurement of lesion (% of organ impacted by lesion)
- **Prediction:** predicting outcome based on image (success of chemotherapy, age of a brain )

# Medical image data is intrinsically challenging

- Lots of modalities with very large image size (but small datasets)
- Non-standardised acquisition (varied devices, set-ups etc)
- Disease patterns in images are very long-tailed
- Labels are sparse and noisy
- Samples are heterogeneous and imbalanced
- Subjectivity in ground-truth
- Can be impossible to de-identify e.g., facial scans
  
- **BUT: generally informative priors** support computational analysis
  - Body to millimeter scale,
  - Structural hierarchy
  - Bilateral symmetry
  - Morphological similarities
  - Known tissue type density/texture/composition signatures
  - Predictable growth
  - Anatomical landmarks

# Unsupervised learning

## Example of unsupervised medical anomaly detection



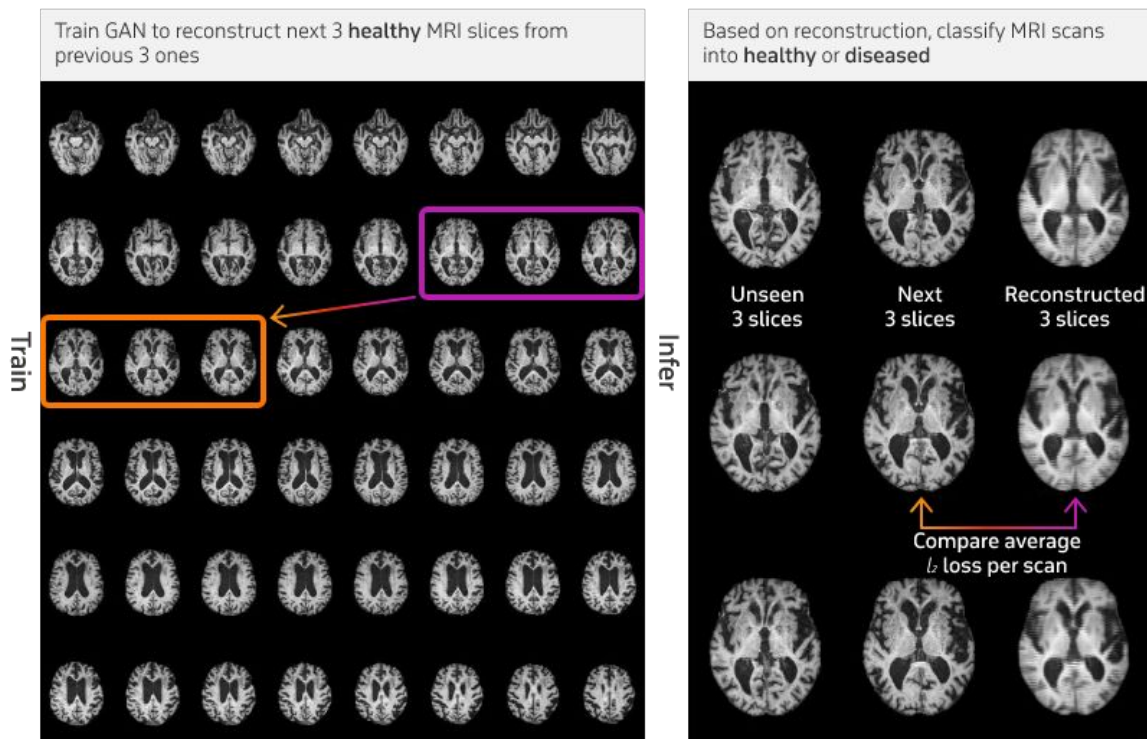

Data source: [bmcbioinformatics.biomedcentral.com](https://bmcbioinformatics.biomedcentral.com)—MADGAN: unsupervised medical anomaly detection GAN using multiple adjacent brain MRI slice reconstruction, 2021

# Label challenges require alternative training paradigms



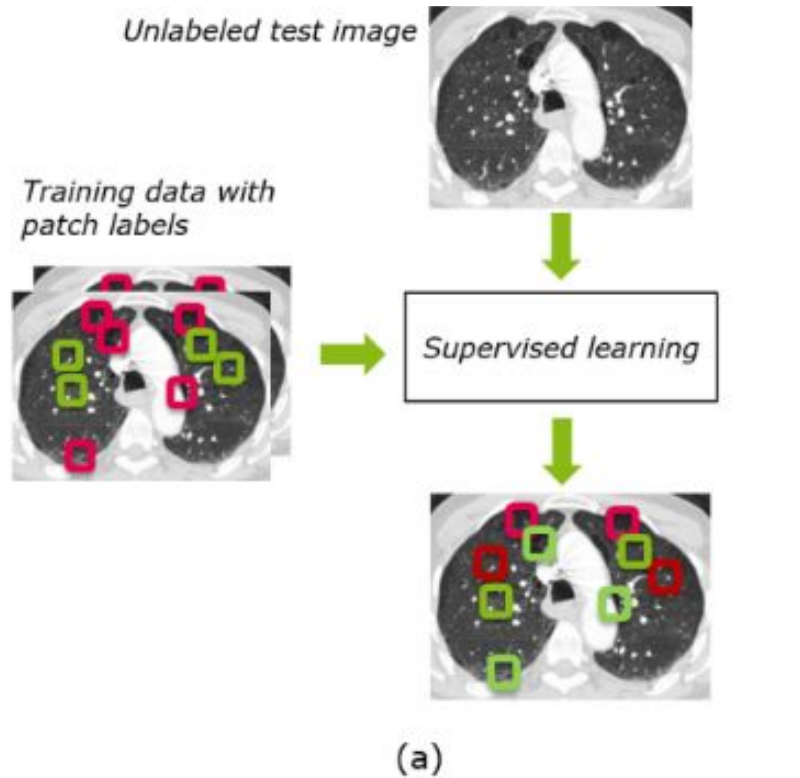

Supervised learning

# Label challenges require alternative training paradigms

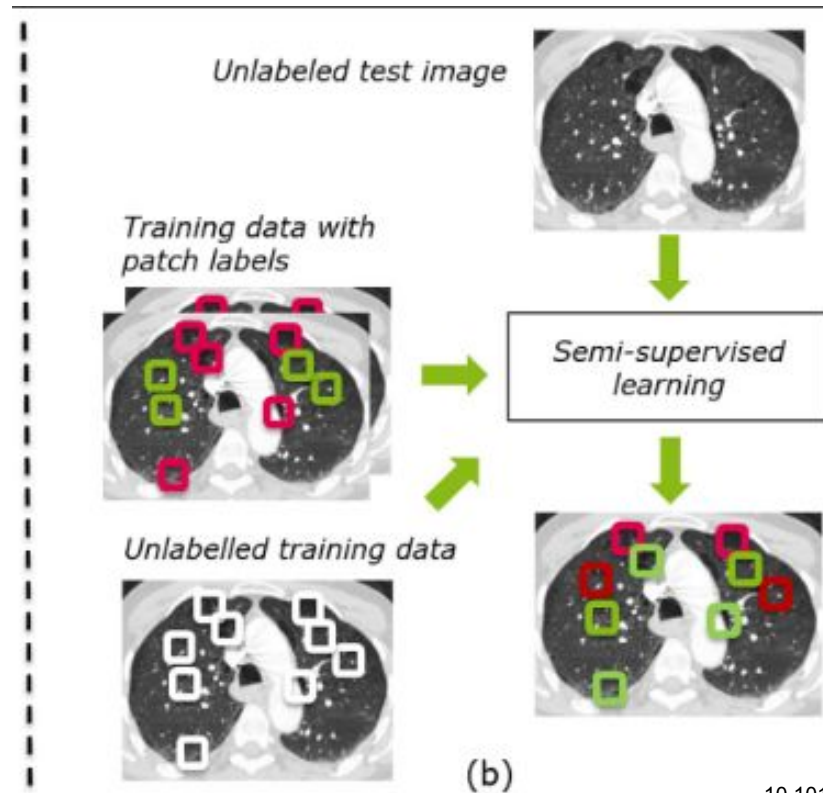

10.1016/j.media.2019.03.009

Supervised learning

Semi-supervised learning

# Label challenges require alternative training paradigms



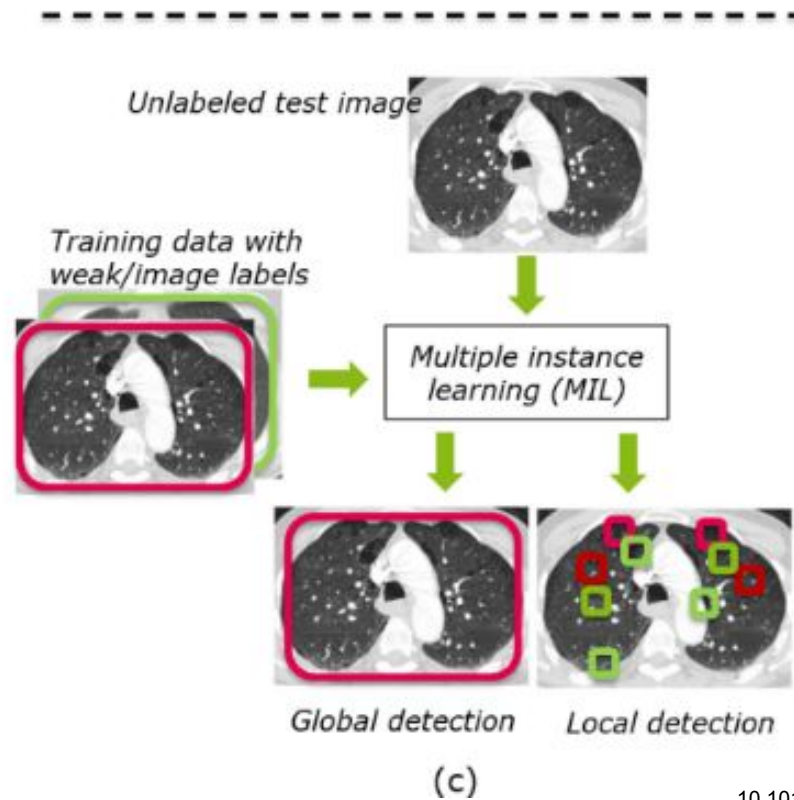

10.1016/j.media.2019.03.009

Supervised learning

Semi-supervised learning

Multiple Instance Learning

# Label challenges require alternative training paradigms



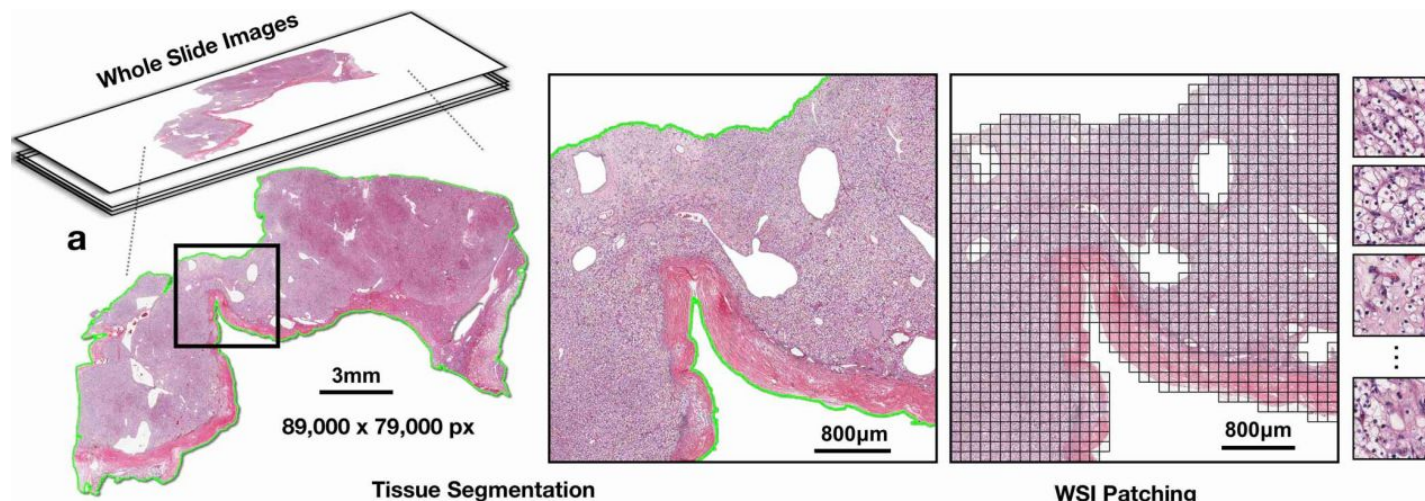

## Multi-Instance Learning

Whole Pathology Image

Normal

Cancerous

Image is labelled as cancerous because of one part

Broken up into patches ("instances")

Entire "bag" of "instances" still labelled as cancerous

But now we can learn features based on the instances

Supervised learning

Semi-supervised learning

Multiple Instance Learning

# Label challenges require alternative training paradigms



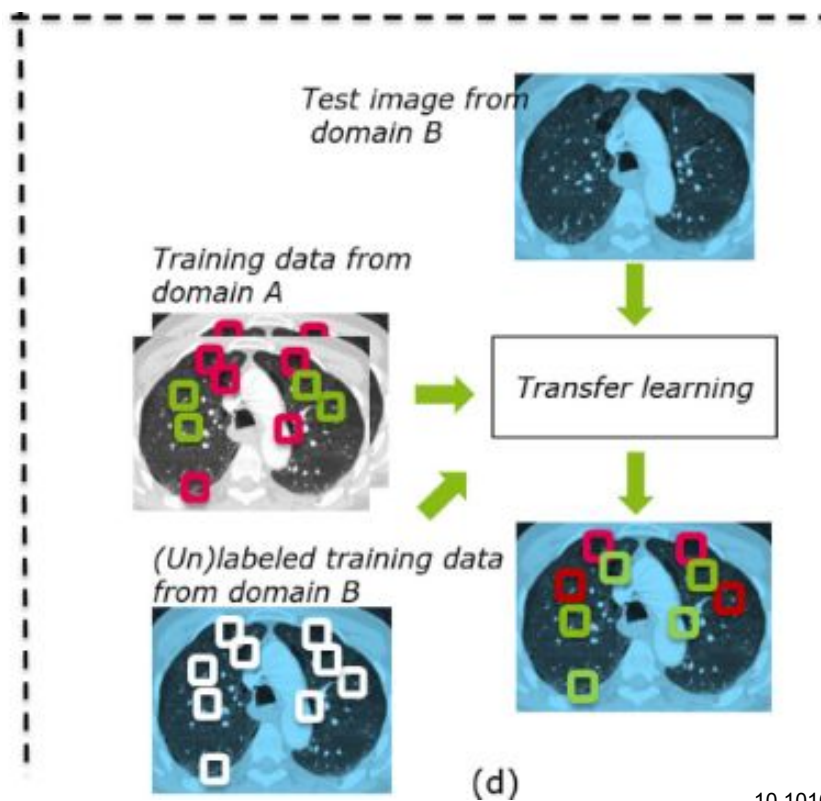

10.1016/j.media.2019.03.009

Supervised learning

Semi-supervised learning

Multiple Instance Learning

Transfer Learning

# Feature Extraction: Raw Data -> Discriminative Data



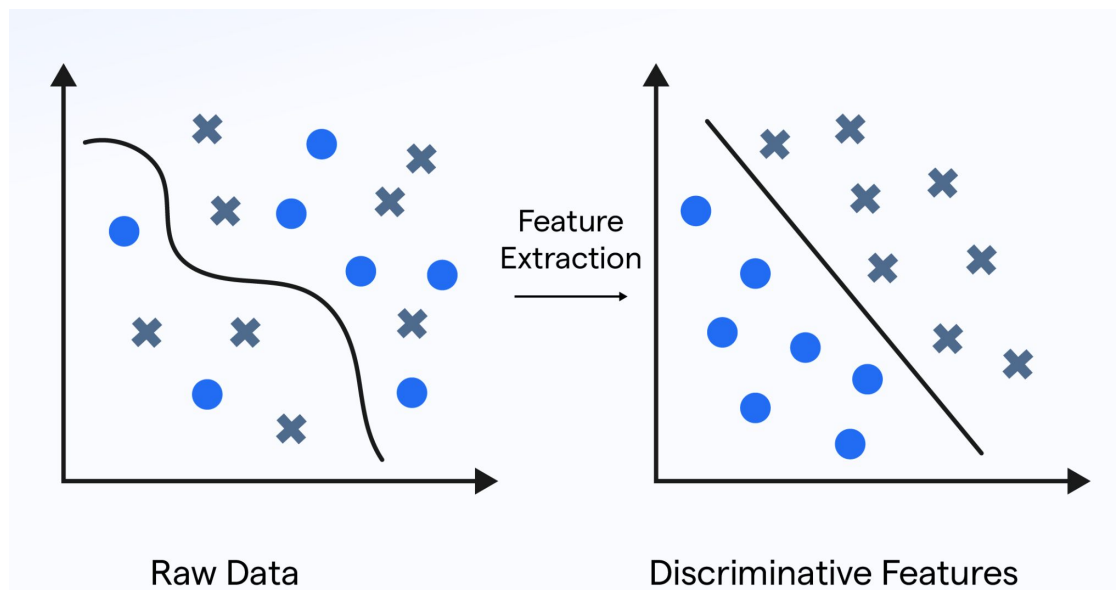

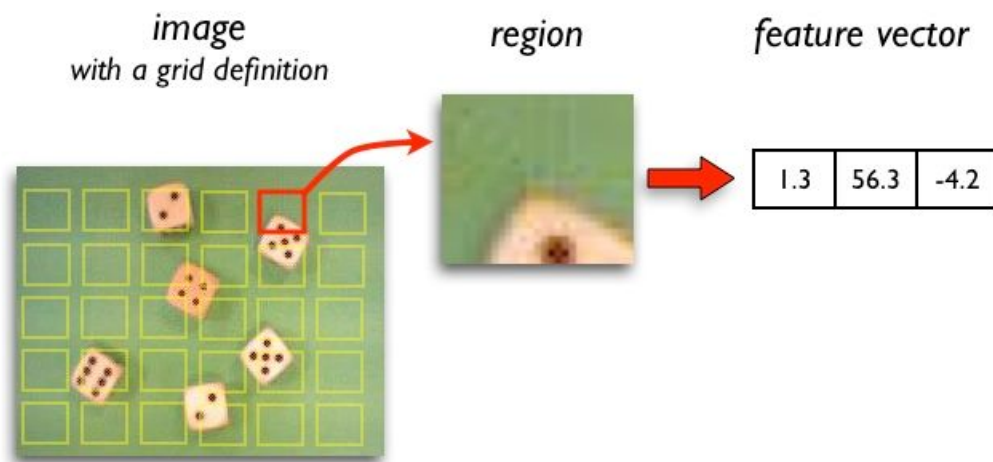

# Traditional Computer Vision

- Thresholding: pixels  $\geq$  certain set to max
- Edge detection: changes in brightness
- Segmenting: grouping thresholded areas enclosed by edges
- Curve detection: edges adjacent to one another
- Optical flow: detection of movement



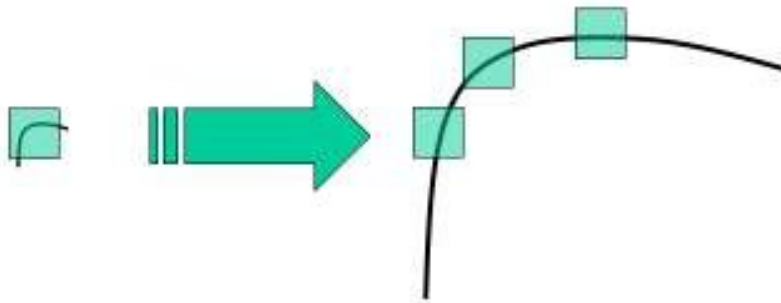

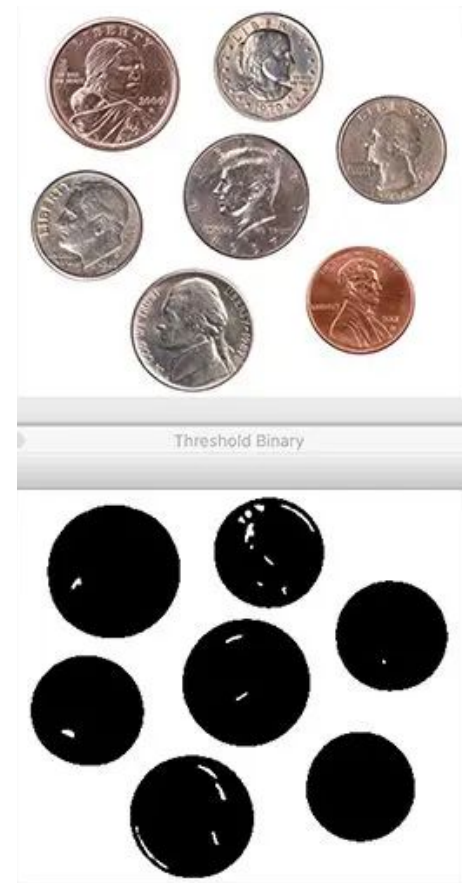

<https://pyimagesearch.com/2021/04/28/open-cv-thresholding-cv2-threshold/>

# More complex traditional methods

- Scale-Invariant Feature Transform (SIFT)
- Speeded Up Robust Features (SURF)
- BUT, manual feature engineering is difficult, time-consuming, and often doesn't generalise well



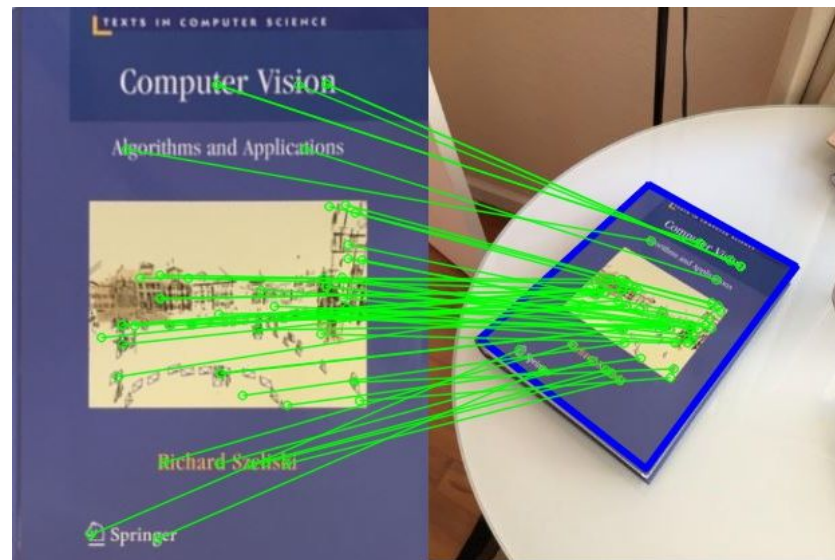

<https://stackoverflow.com/questions/51693427/sift-object-matching-in-python>



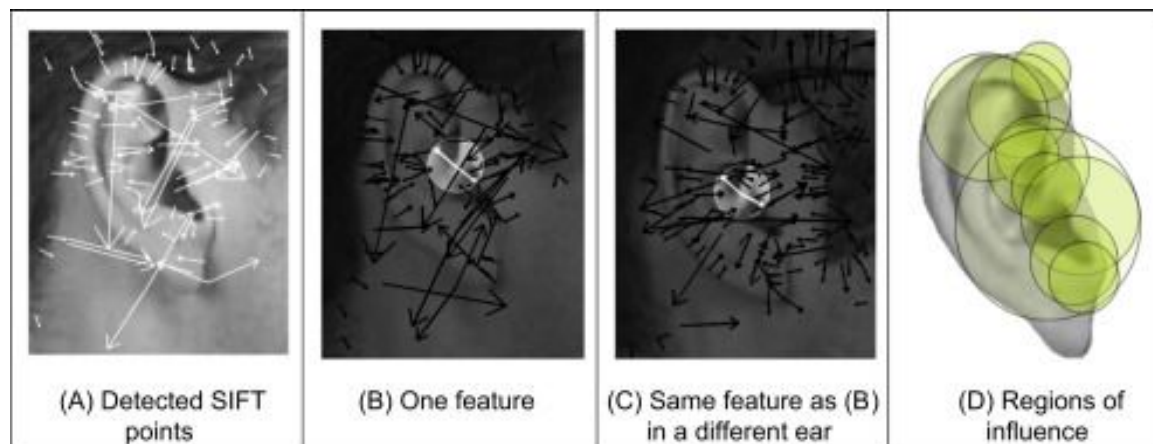

How do we do analyse images without  
feature engineering?

# Deep Learning discovers feature representations

## Classic Machine Learning

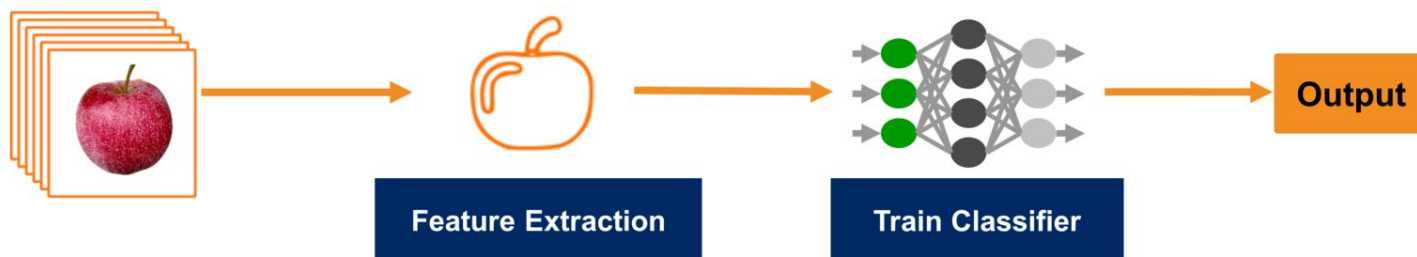

## Deep Learning



# Neural Networks

- Need: efficient models that capture high-dimensional non-linear relationships
- Solution: stack many simple models with a non-linearity (e.g., logistic / ReLU)
- **Neural Networks:**

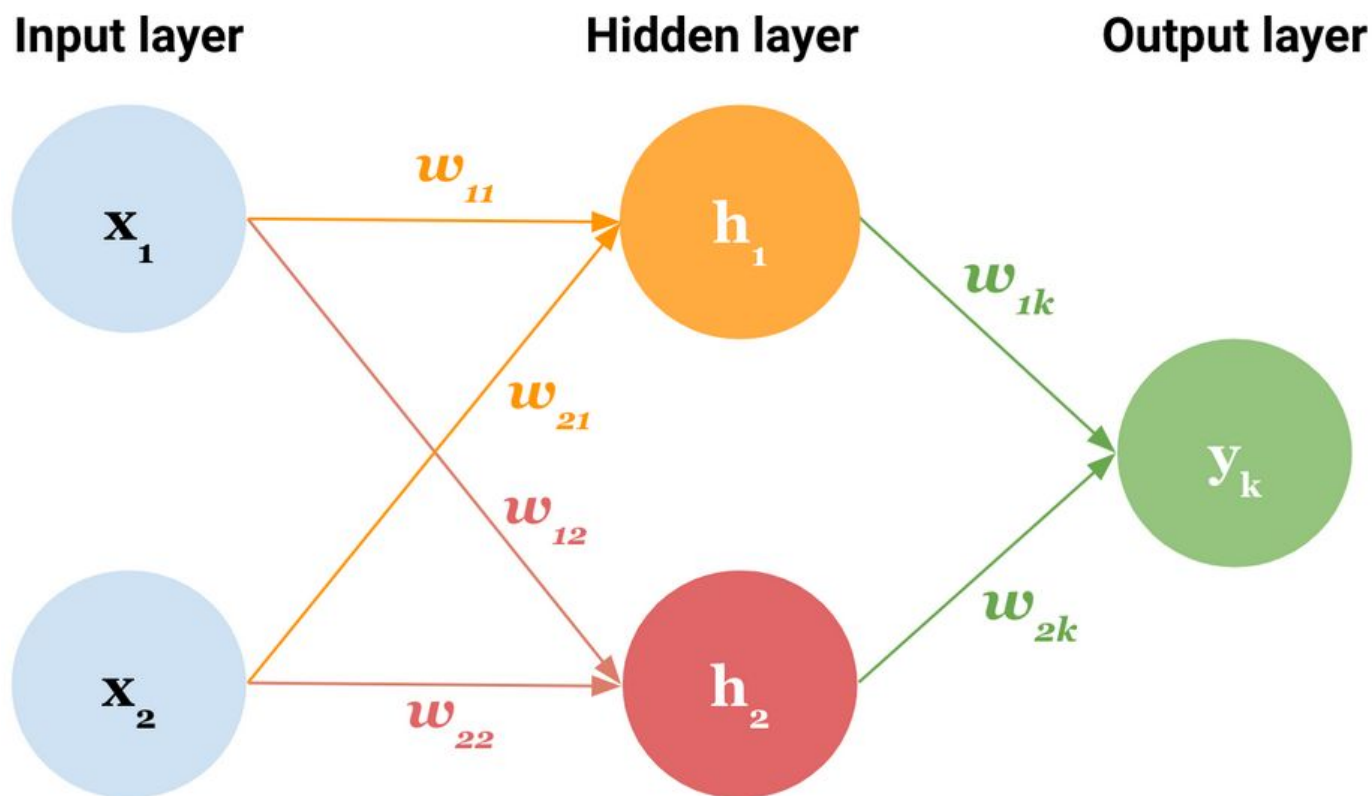

# Interactive Example of a Neural Network

<https://playground.tensorflow.org>



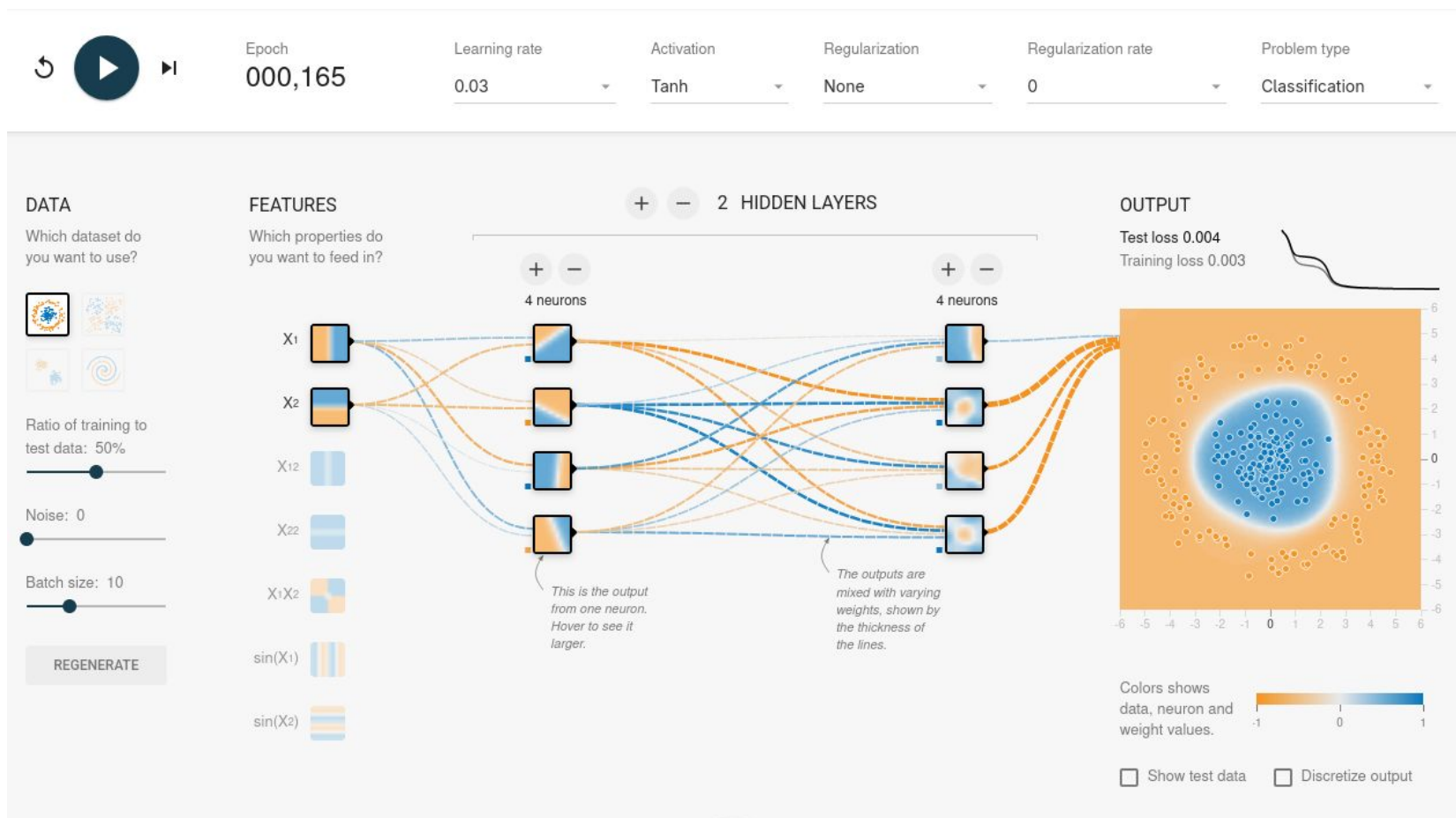

# Convolutions capture spatial relations



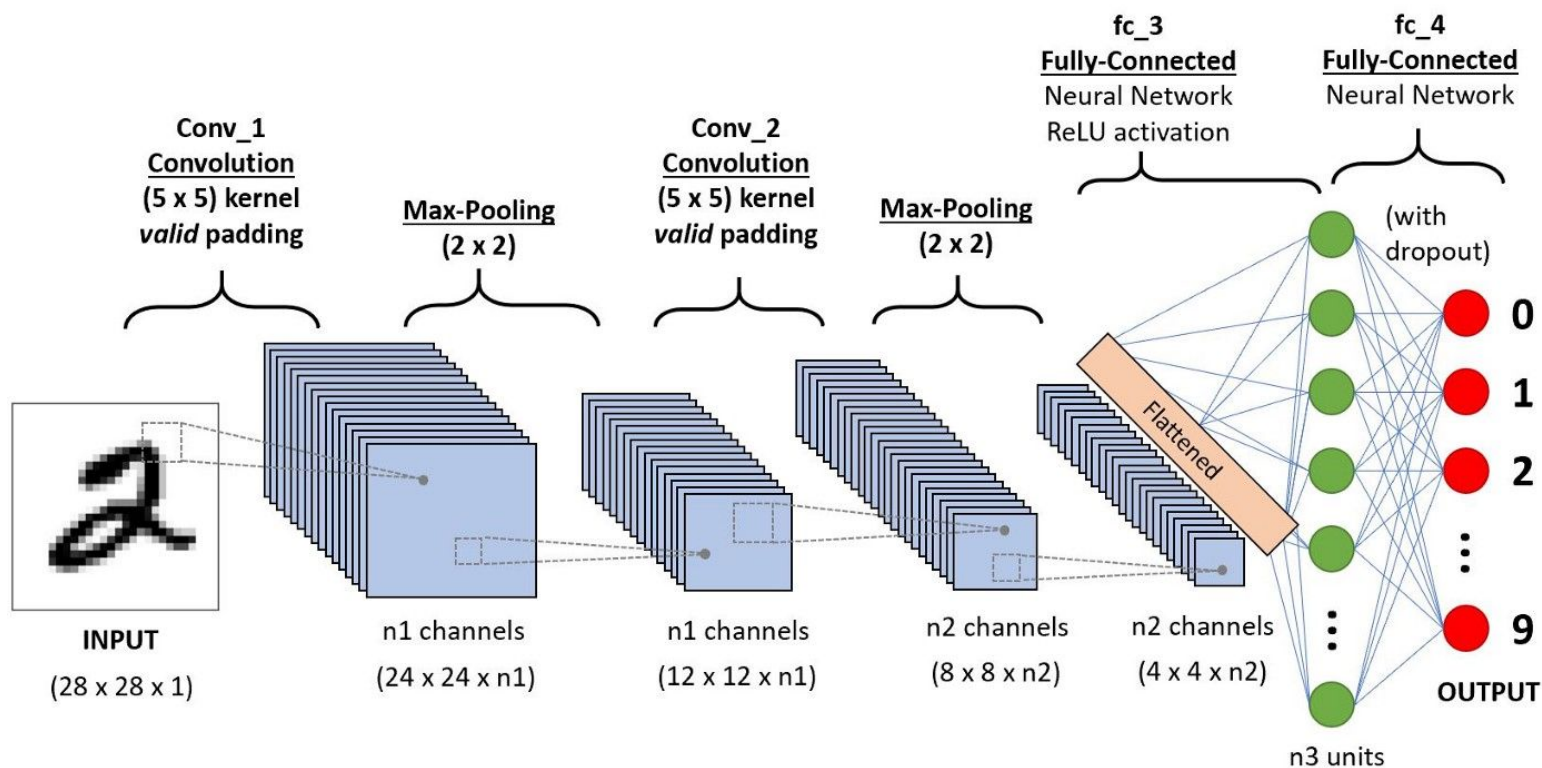

# Convolutions capture spatial relations



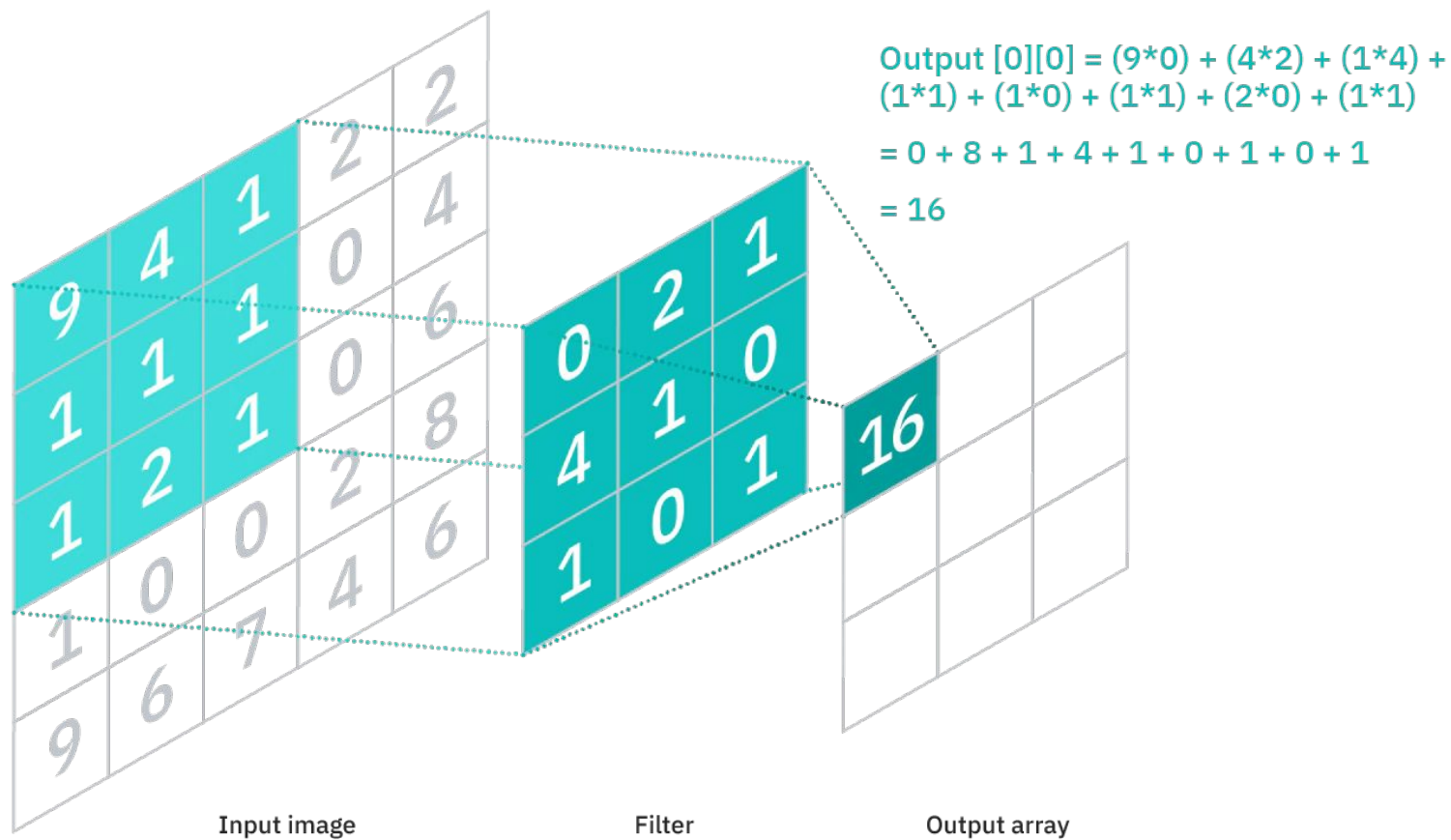

# Convolutions capture spatial relations



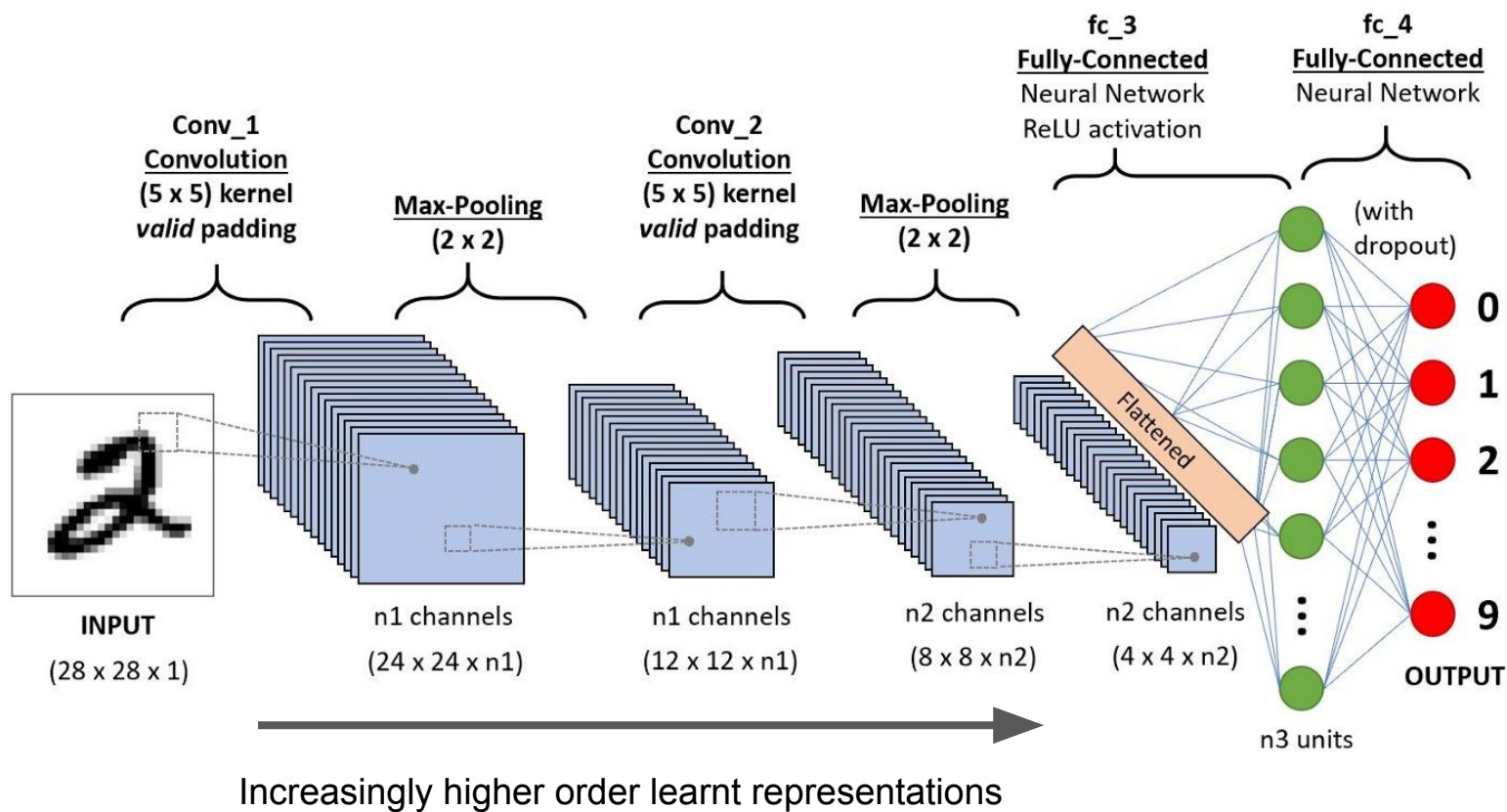

# Convolutions capture spatial relations



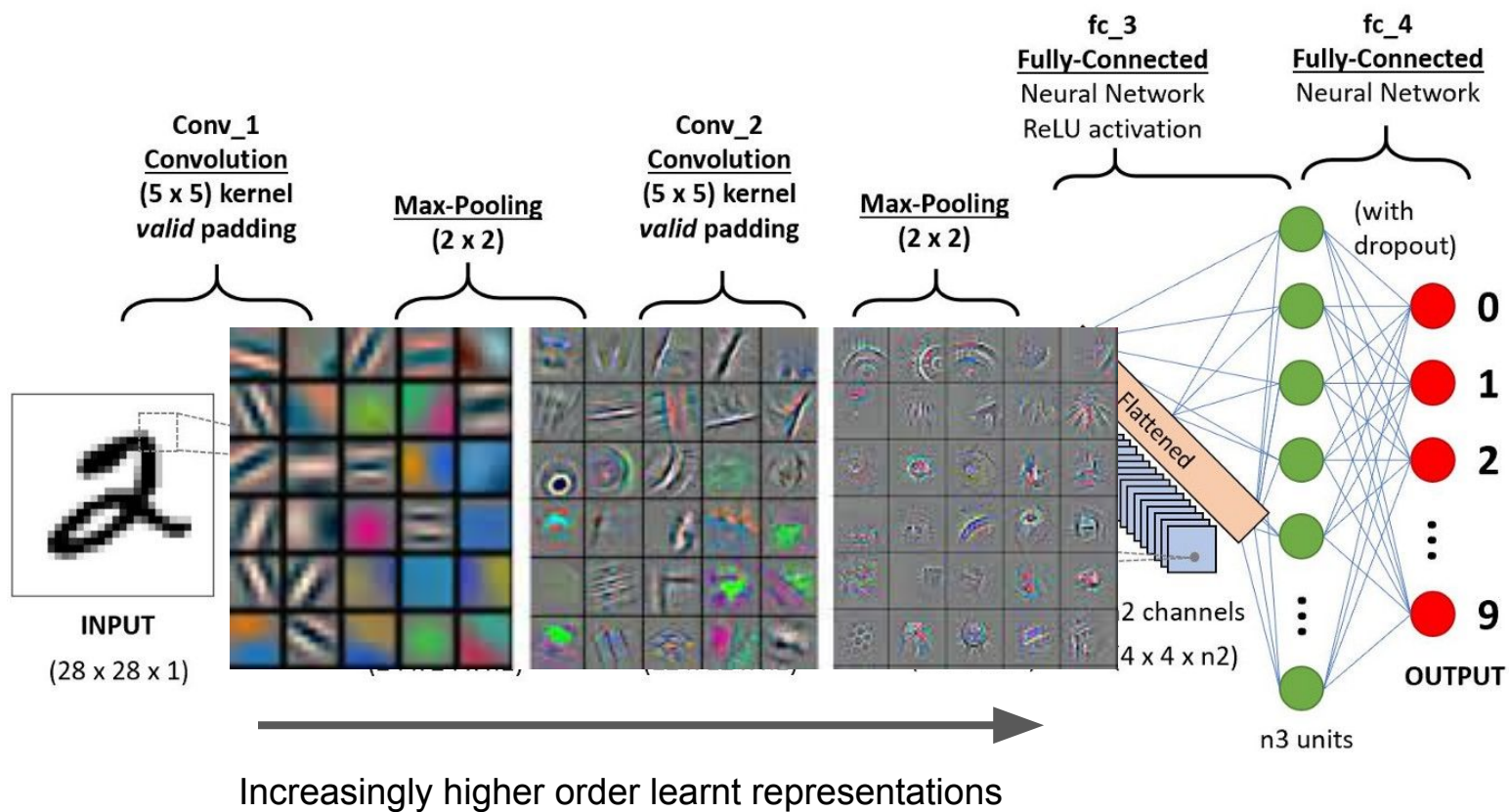

# Convolutions capture spatial relations

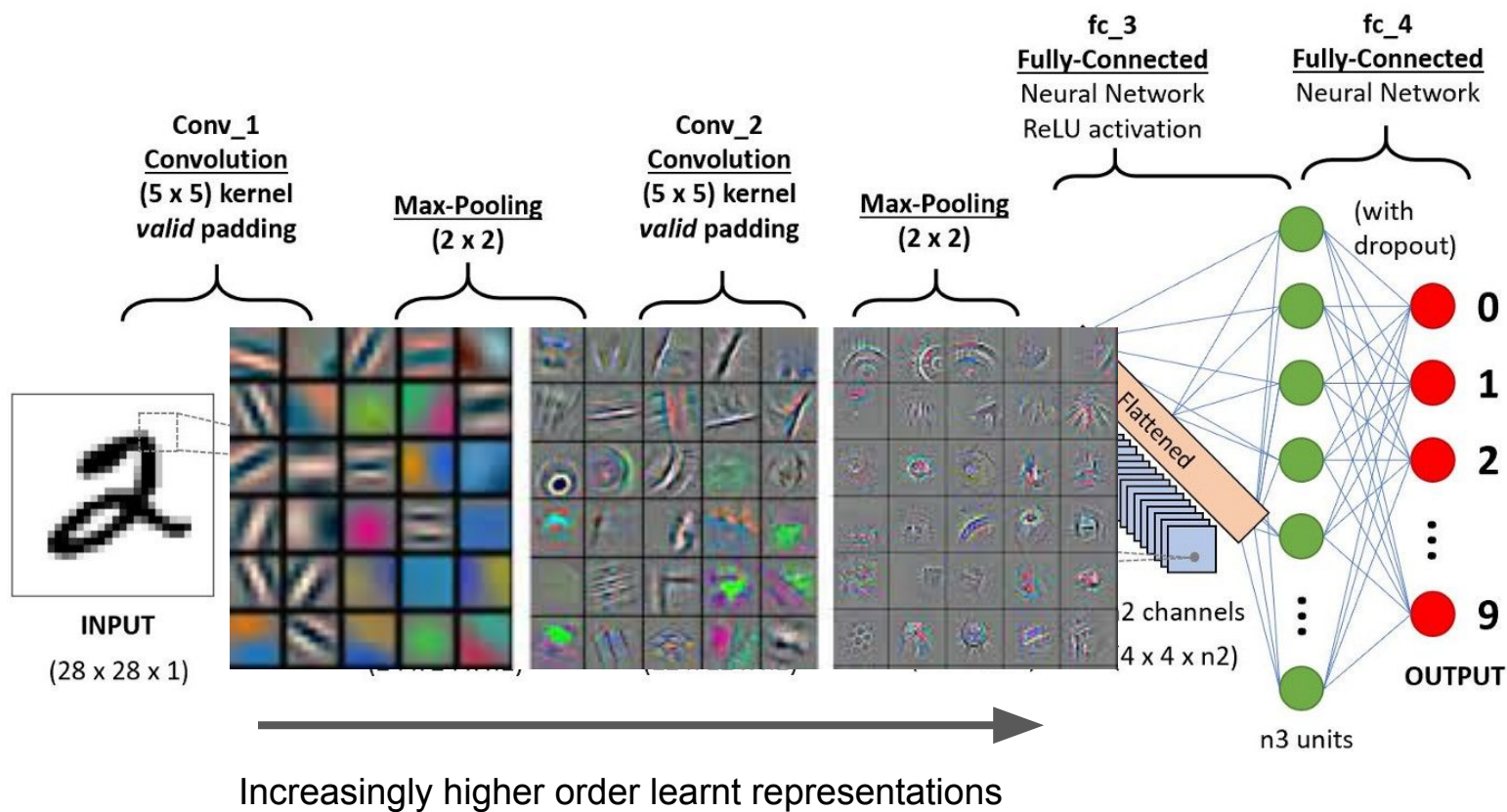

- Can use convolutions in more complex architectures (attention, resnets, transformers etc).

# Aside: CNNs can be used for non-image spatial data



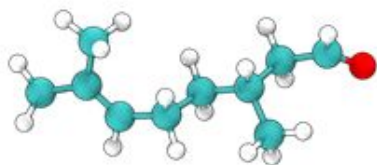

<https://distill.pub/2021/gnn-intro>



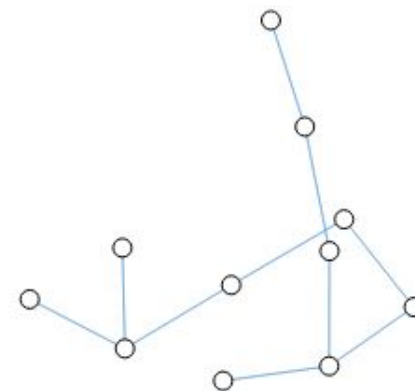

# Aside: CNNs can be used for non-image spatial data



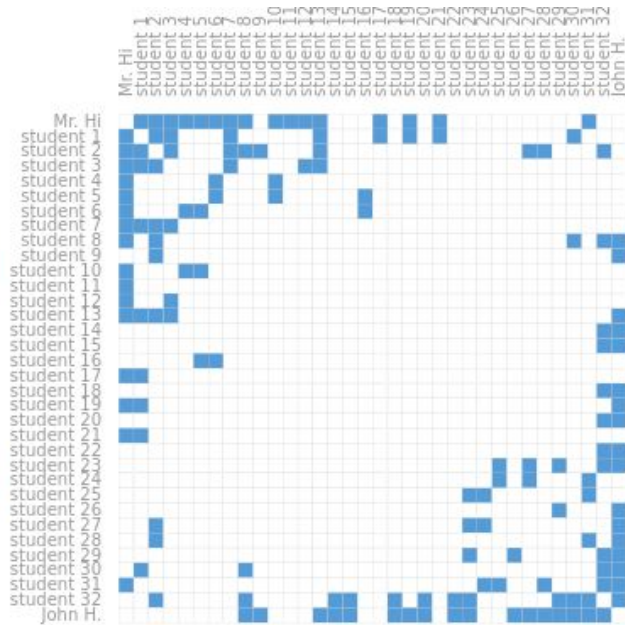

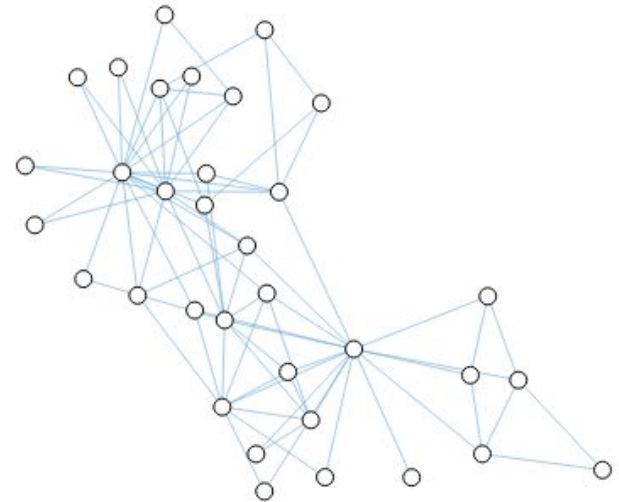

<https://distill.pub/2021/gnn-intro>

- Graph neural networks

# Aside: CNNs can be used for non-image spatial data



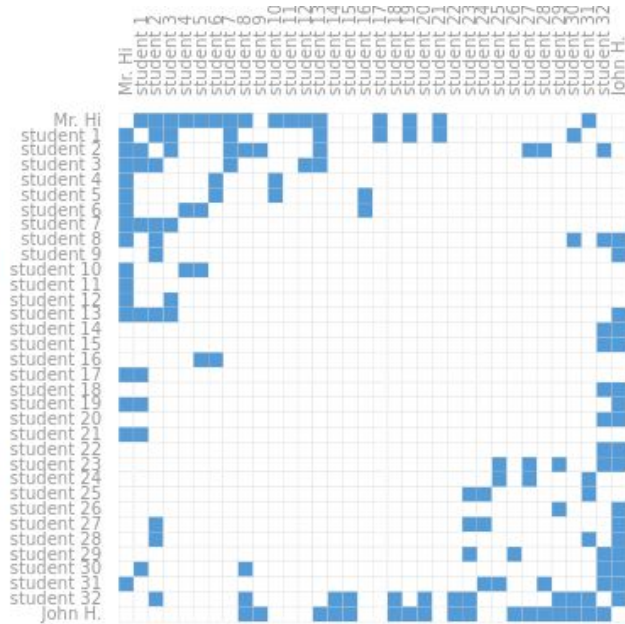

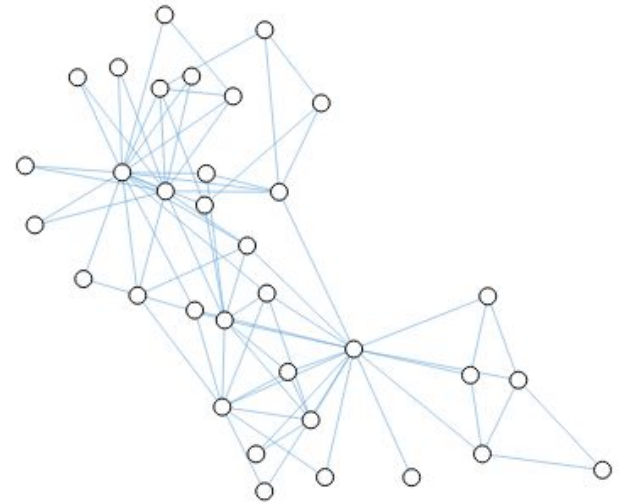

<https://distill.pub/2021/gnn-intro>

- Graph neural networks
- Text data (semantic networks)

# Aside: CNNs can be used for non-image spatial data



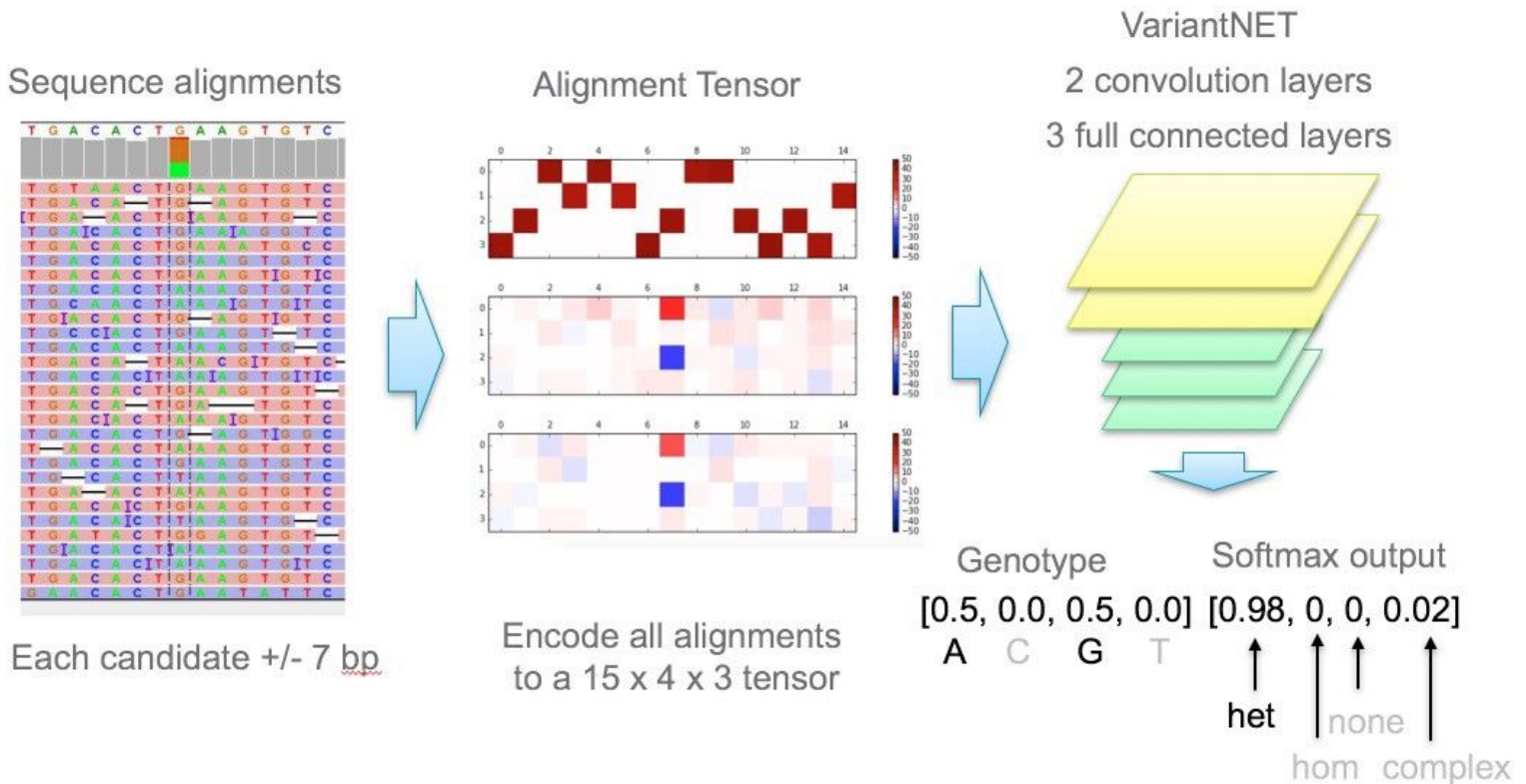

- Graph neural networks
- Text data (semantic networks)
- Mutation calling...

# Better reduced representations via reconstruction

**VAE:** maximize  
variational lower bound

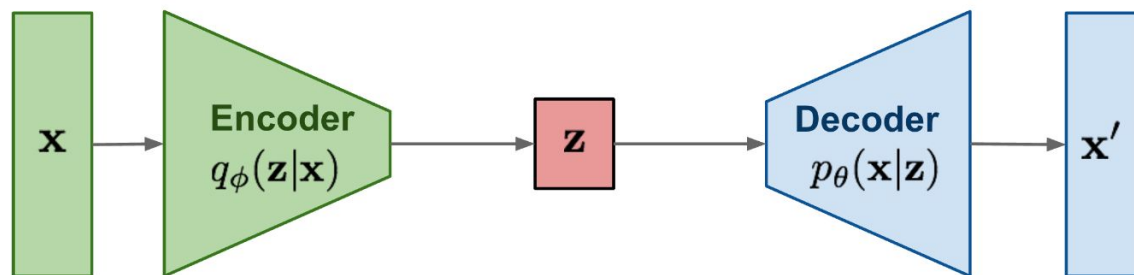

**Flow-based models:**  
Invertible transform of  
distributions



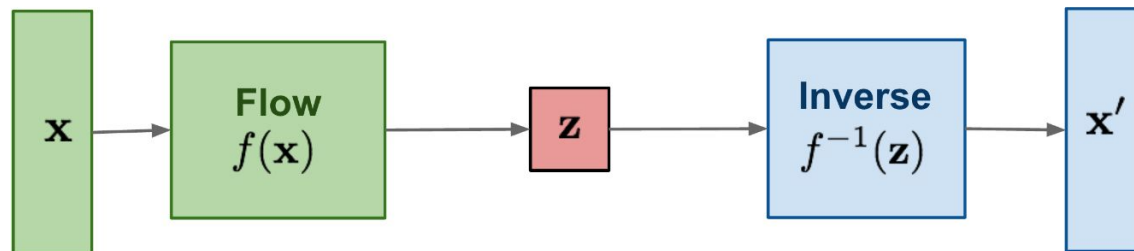

# U-Net forms basis of most SOTA approaches

- Encoder-decoder architecture
- Down and up-convolutions
- Convolutions get features but lose spatial relations (Down)
- Rebuild spatial relations (Up)

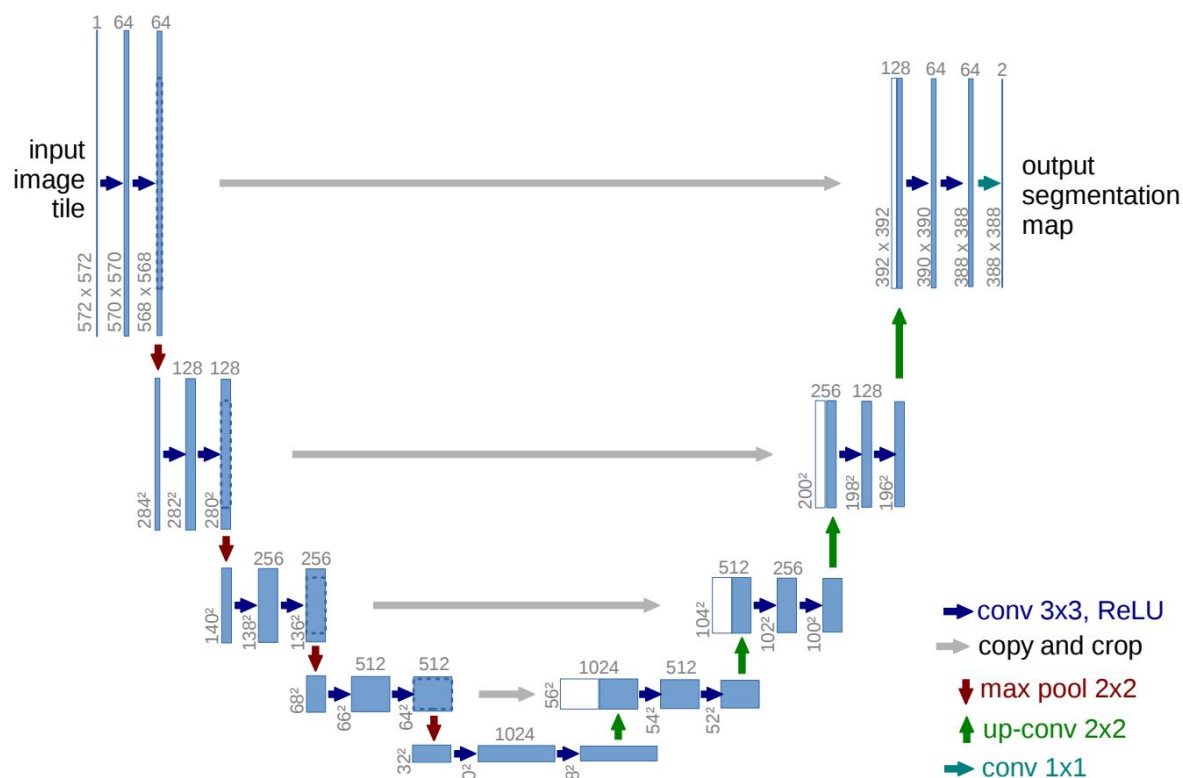

**Fig. 1.** U-net architecture (example for 32x32 pixels in the lowest resolution). Each blue box corresponds to a multi-channel feature map. The number of channels is denoted on top of the box. The x-y-size is provided at the lower left edge of the box. White boxes represent copied feature maps. The arrows denote the different operations.

# Vision Transformers similar idea but with attention

Compact  
Convolutional  
Transformer

Compact  
Vision  
Transformer



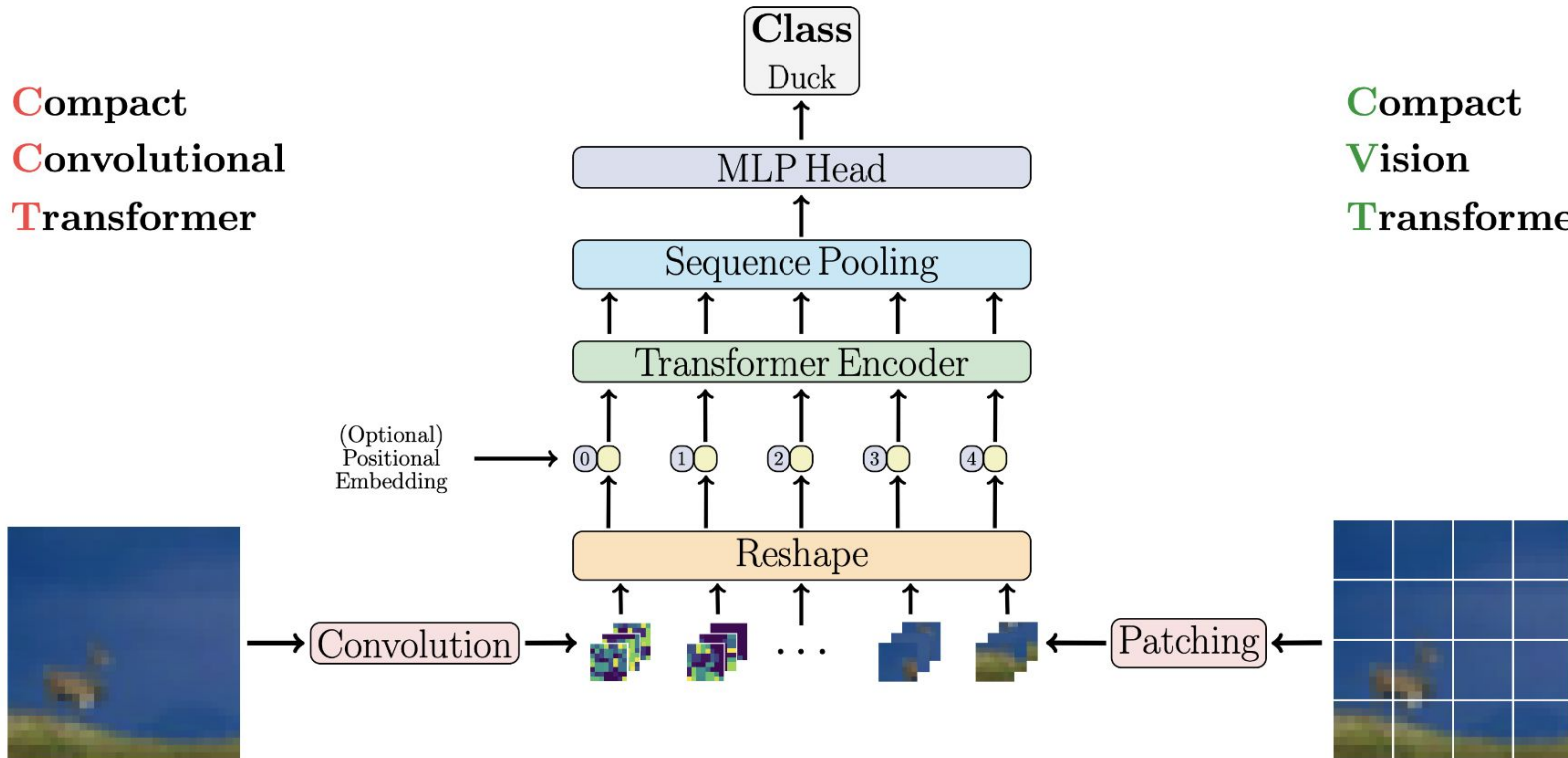

Didn't you say training data is hard to get?

# Making your data go further: augmentation

- Apply affine and pixel transformations to your data -> more training samples



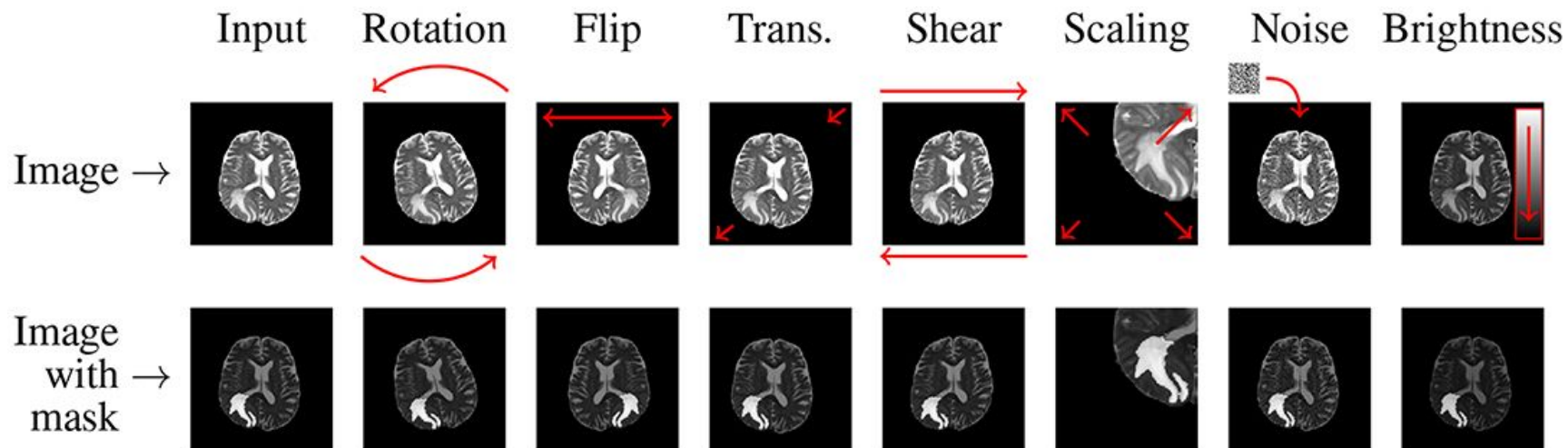

(*Aside: how can data generated from existing images create meaningfully novel signal? Think of augmentation as smoothing the discrete distribution of images OR as applying a prior on image variability)*

Feels a bit like manual feature engineering,  
can we automate this?

# Yes! Generative Adversarial Network



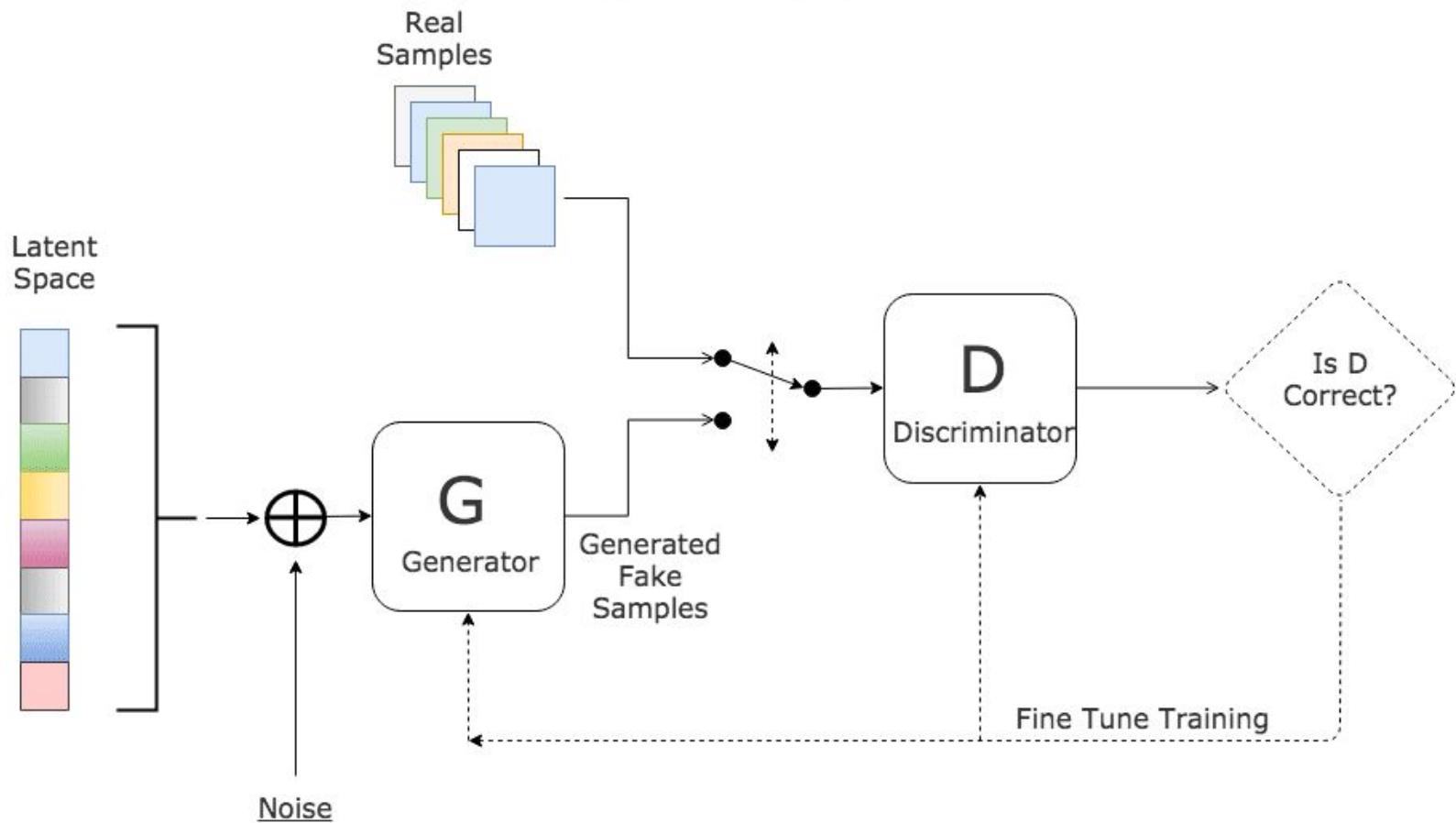

# Diffusion: smoothing image space with random noise

**Diffusion models:**  
Gradually add Gaussian noise and then reverse



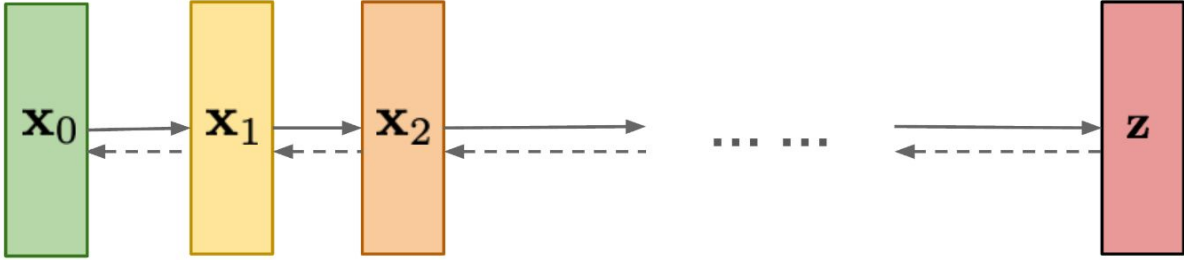

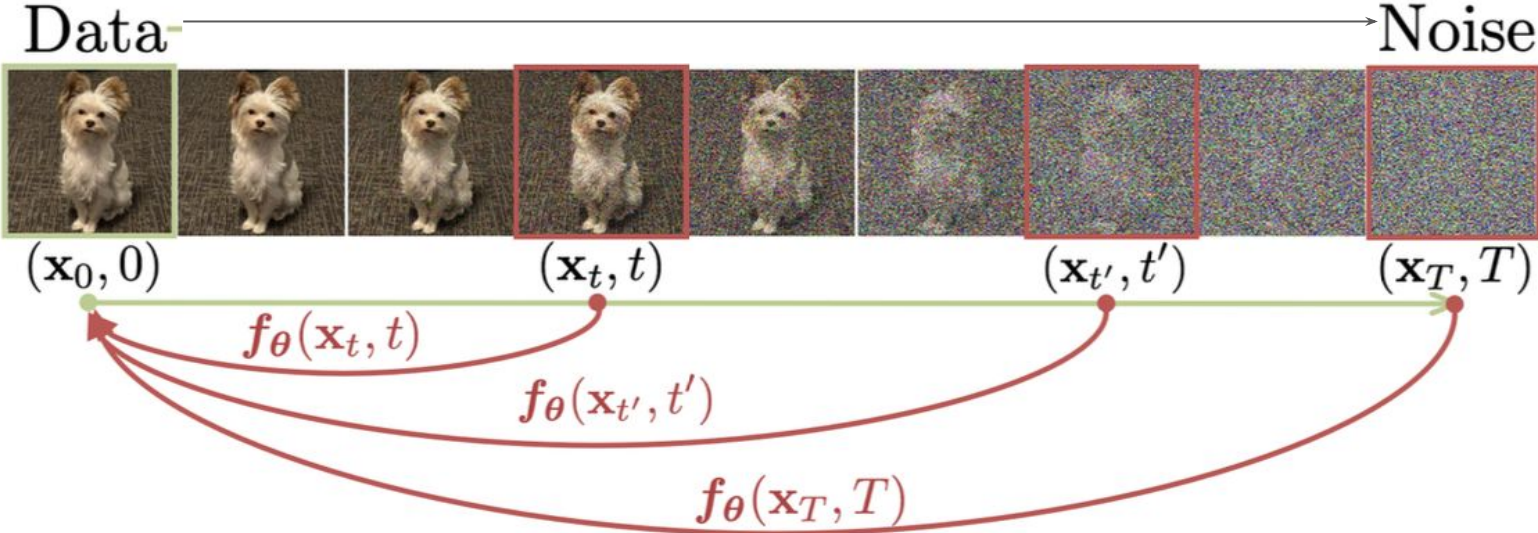

Also: learnt augmentations

Can we use different image data then tune?

# Transfer learning



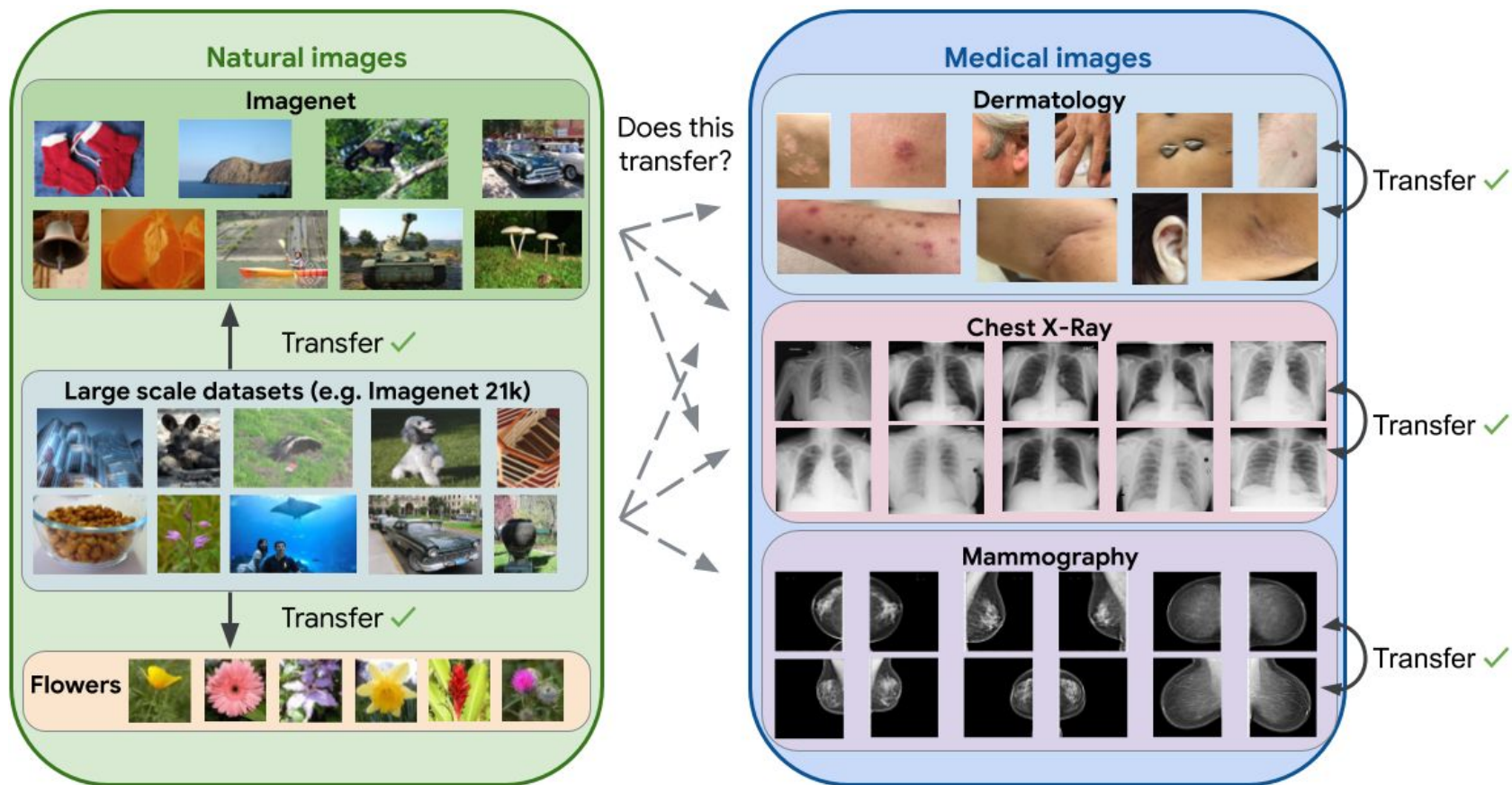

arxiv:2101.05913

What about if we have bad labels?

# Bad text labels, bad images -> why not embed both?

- OpenAI's Contrastive Language-Image Pre-training (CLIP)
- Use 400 million images trawled from internet (with variable quality labels)
- Initial training: 30 days 592 GPUs -> \$1,000,000 equivalent cost

## 1. Contrastive pre-training



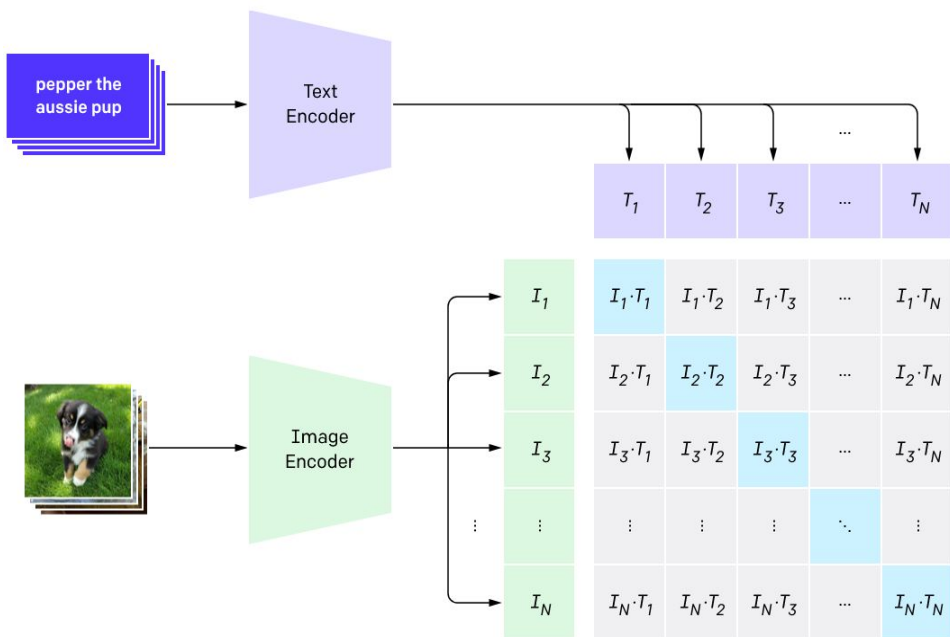

## 2. Create dataset classifier from label text



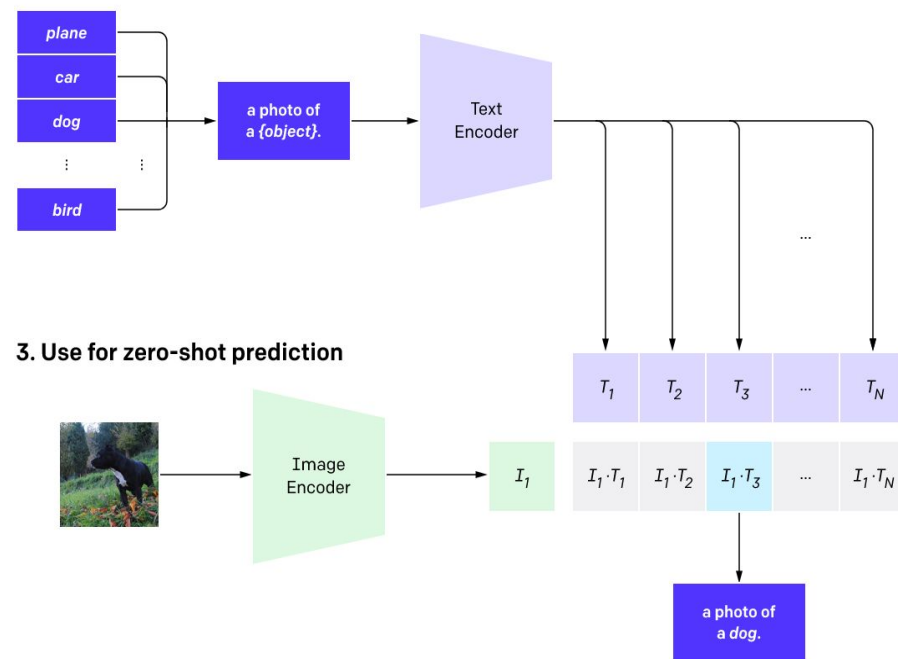

## 3. Use for zero-shot prediction

So, can we use these clinically?

# “Human-level” performance is possible in some contexts



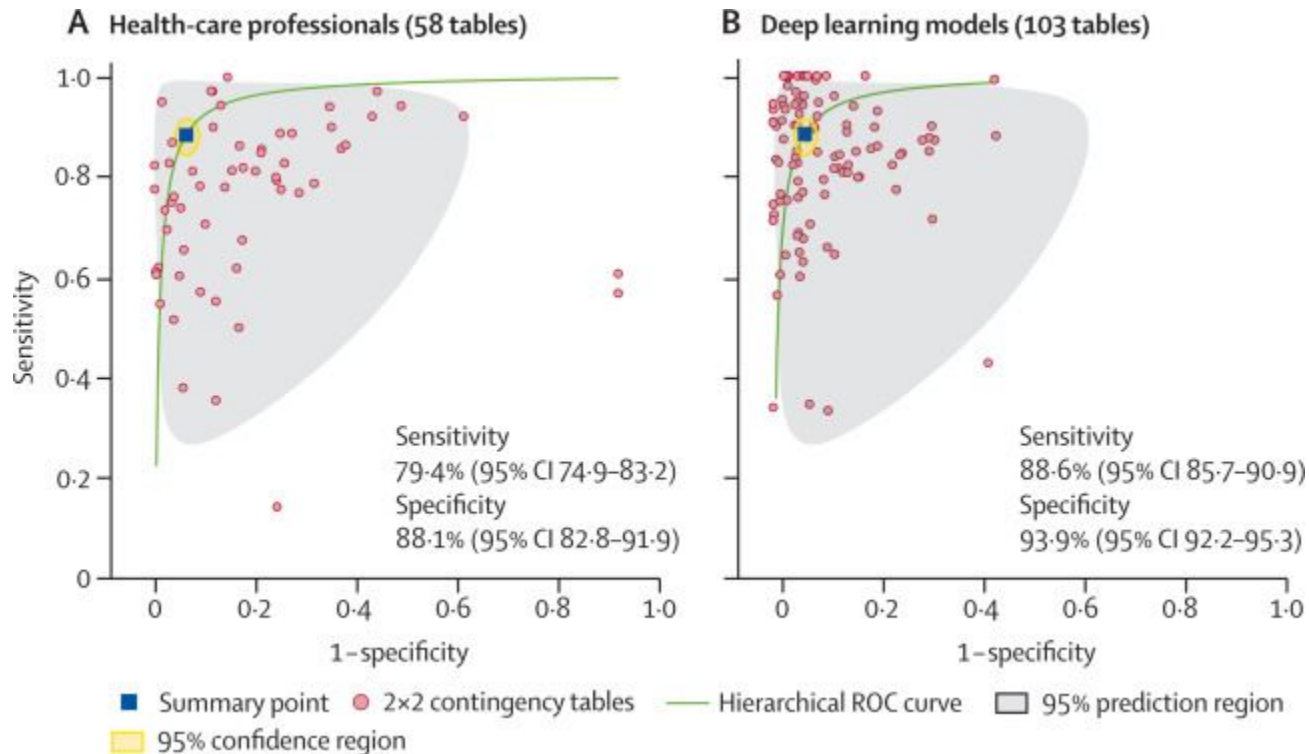

Great, so why don't we use these all the time?

# COVID-19 Case Study

## Common pitfalls and recommendations for using machine learning to detect and prognosticate for COVID-19 using chest radiographs and CT scans



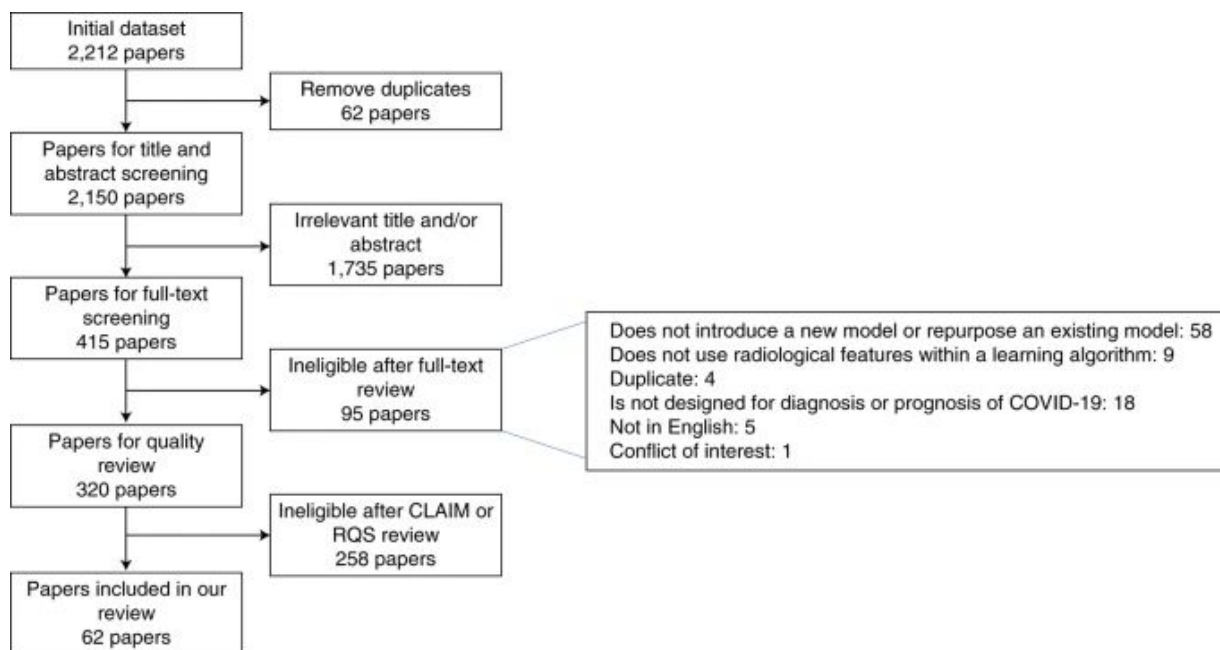

# COVID-19 Case Study

- 252/320 deep-learning papers
- 215 failed standard quality checks:
  - 132 (61%) didn't include clear description of how final model was selected
  - 125 (58%) didn't provide documentation of image pre-processing
  - 105 (49%) didn't provide sufficient details of training approach (optimizer, loss function, LR)
- 37 passed quality checks:
  - 29 had no external validation
  - 30 had no sensitivity analysis
  - 26 didn't report data demographics
  - 25 didn't assess significance of results (statistics)
  - 23 did not report confidence intervals
  - 22 did not discuss their limitations, biases, generalizability

**2,212 papers on simple clinical problem**

**0 evaluated as being usable clinically**

# Proper external testing shows systematic overestimation

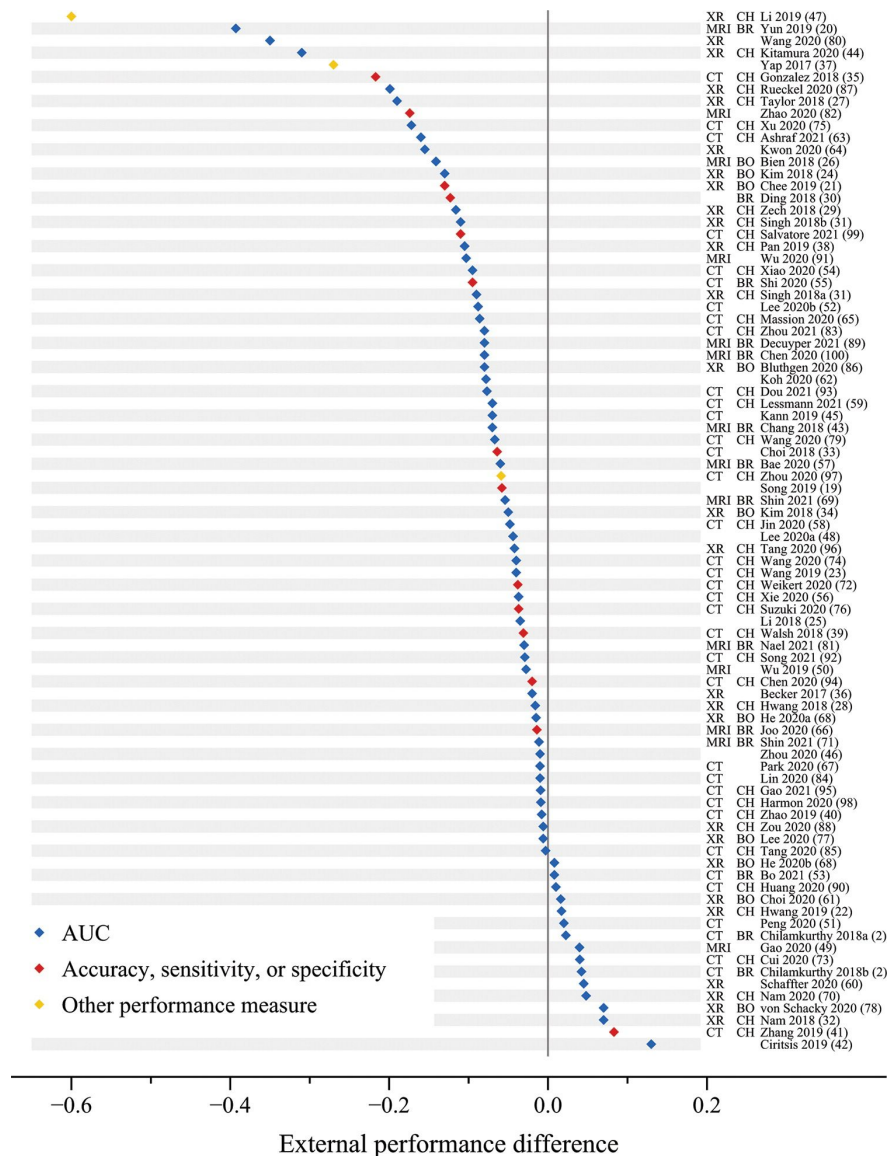

# Data Challenges

- Reliable and repeatable labelling



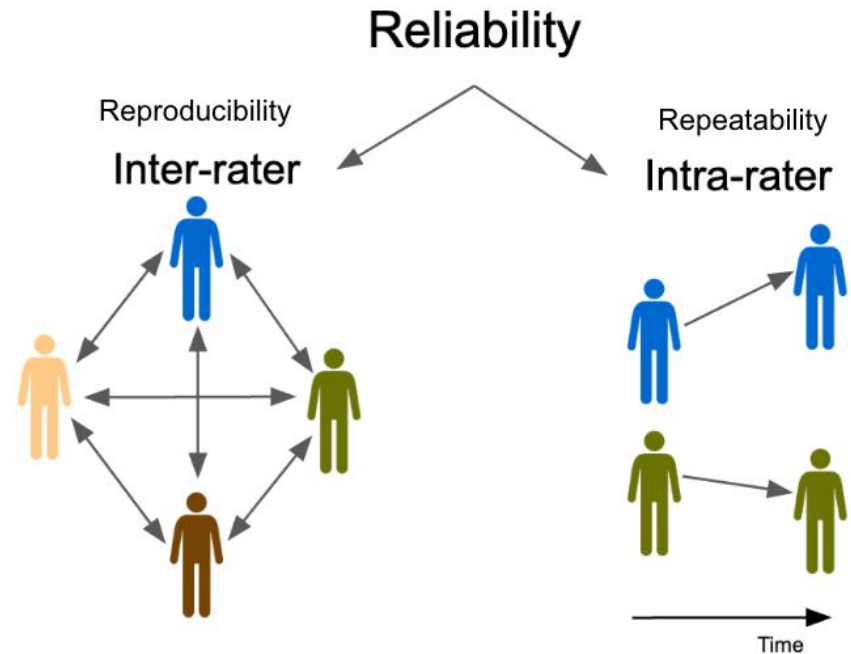

- Too much of the wrong data
  - Few clinical questions come as well-posed discrimination tasks
  - Few datasets exist with appropriate data for clinical questions
- Dataset availability distorts research:



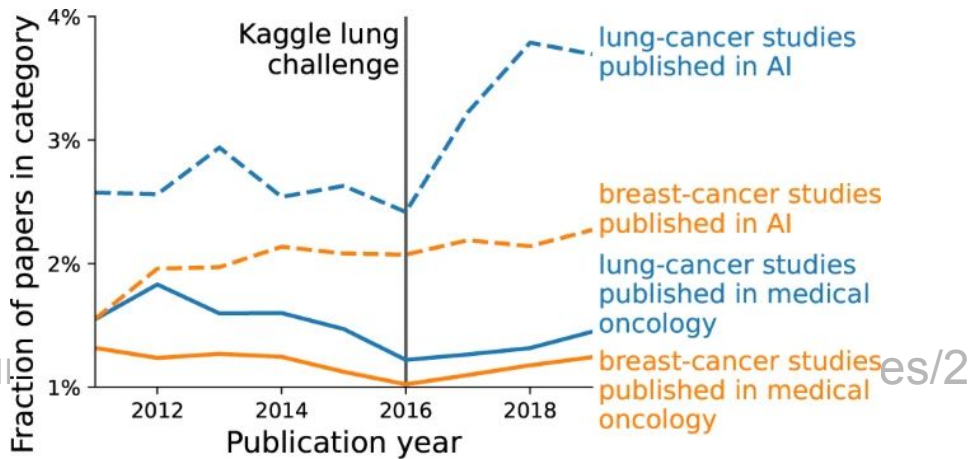

# Domain Shift: distributional change from training to deployment

**Covariate Shift:** images look different but mean the same.

- Imaging equipment (GE vs Siemens)
- Population demographics (Elderly vs Young)
- Imaging Protocol (Settings/Preparations)
- **Solution:** normalisation & monitor data distributions

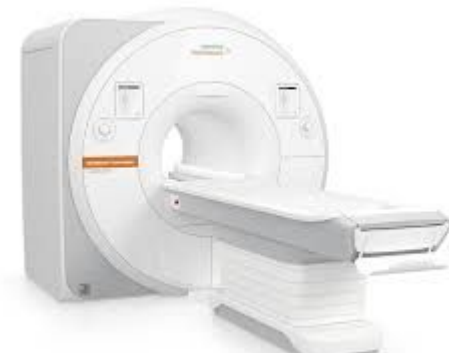

**Concept Shift:** images look similar but mean different things

- Changes in diagnostic criteria
- Changes in treatment
- Changes in disease (e.g., COVID-19 variants)
- **Solution:** monitor performance & re-train



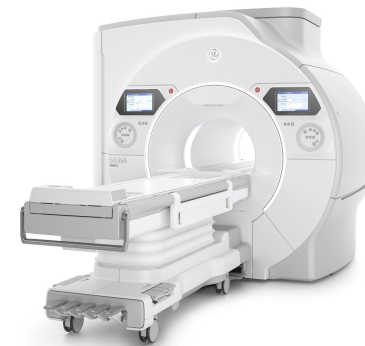

Original Data



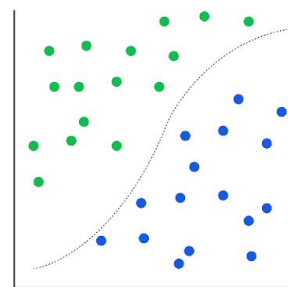

Real concept drift



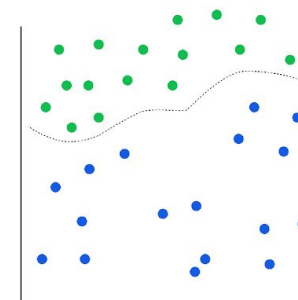

$p(y|X)$  changes

# Evaluation Challenges

- Evaluation error is often larger than algorithmic improvements
- Evaluation noise: public test-set vs private test-set performance on kaggle.
- Positive = public better than private (overfitting)
- Negative = private better than public
- Brown bar = improvement between best model and 10th percentile model

## Evaluation noise in Kaggle competitions

Lung cancer Classification  
Prize: \$1 000 000  
Test size: max 1K

Schizophrenia Classification  
Incentive: publications  
Test size: 120

Prostate cancer Diagnosis (regression)  
Prize: \$ 25 000  
Test size: ~1 000

Intracranial hemorrhage Detection (classification)  
Prize: \$ 15 000  
Test size: 120 000

Pneumonia Detection (localization)  
Prize: \$ 30 000  
Test size: 3 000

Lung pneumothorax Segmentation  
Prize: \$ 30 000  
Test size: max 6k

Covid 19 Abnormality localization  
Prize: \$ 100 000  
Test size: 1 200

Nerve Segmentation  
Prize: \$100 000  
Test size 5.5K



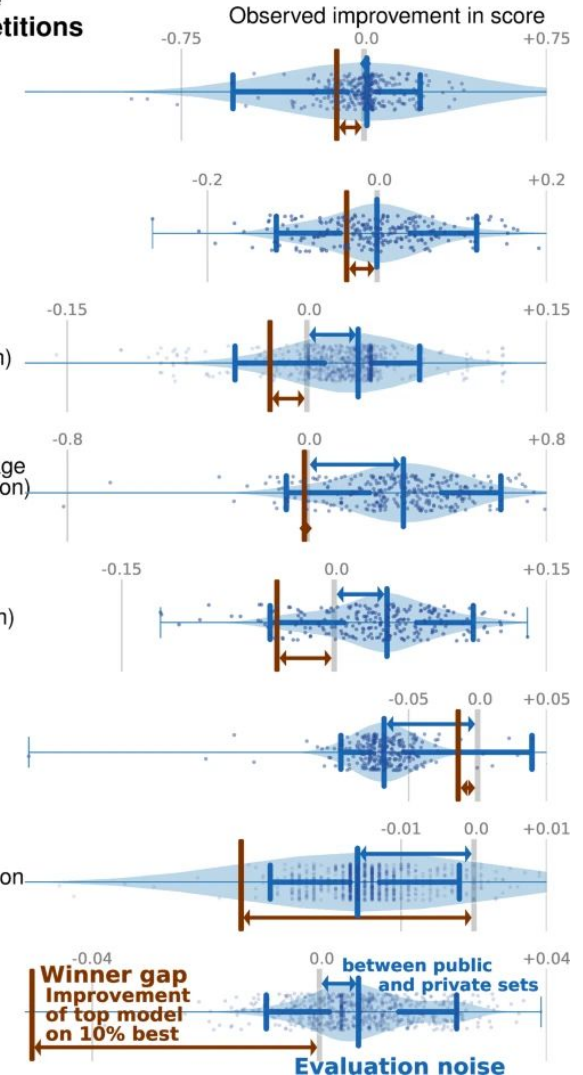

# Incorporation of uncertainty

- High accuracy (or sensitive, specificity,...) does not mean accurate estimation of uncertainty
- Epistemic Uncertainty:  $\text{Var}(E(\hat{y}))$
- Aleatoric Uncertainty:  $E(\text{Var}(\hat{y}))$
- Evidential Deep Learning: predict parameters of distribution
- Conformal Prediction: predict set of compatible labels up to certainty level
- Bayesian Surrogates: approximate posterior distribution using simpler models



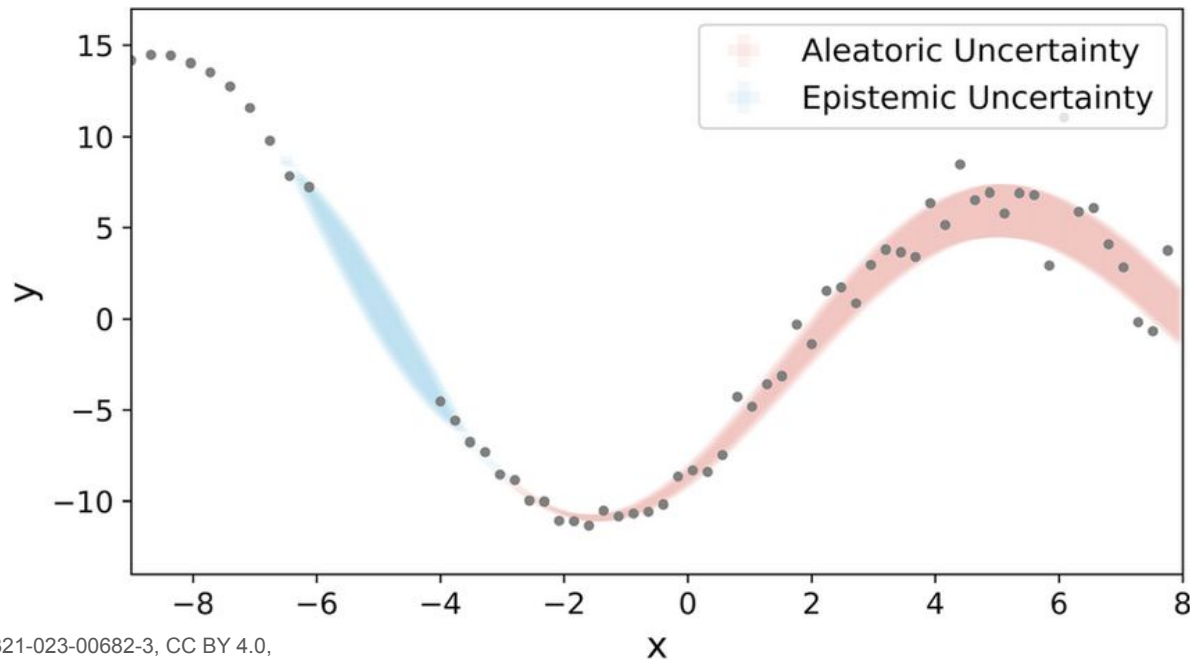

# Legal hurdles are daunting but important

- Commercial software for medical images is a medical device
- Regulated as such.
- Regulatory frameworks actively changing/developing
- Requires explanatory power (still a work-in-progress for deep learning)
- Requires acceptance by clinicians
- Can have unpredictable failure modes!



# Learning Overview

- Many types of medical imaging data and their respective formats
- DICOM file format is ubiquitous but complex
- Medical imaging data analysis involves many different questions
- Lots of different machine learning paradigms are used to handle challenges of medical image data
- Traditional computer vision approaches
- Deep learning enables learning features/representations
- Convolutions key to capturing spatial relationships
- Augmentation and generative models enable better training with limited data
- Transfer learning and joint-embedding transformer models hugely expand training options
- Machine learning in medical image analysis is very promising but has several major hurdles to broad acceptance